

johan@starre.se

Anatomi Skelettet Specifik

johan@starre.se





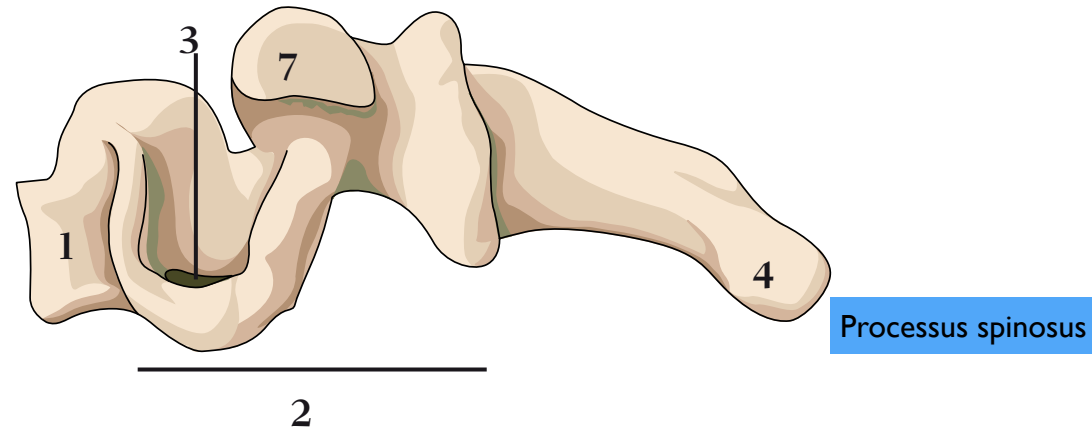

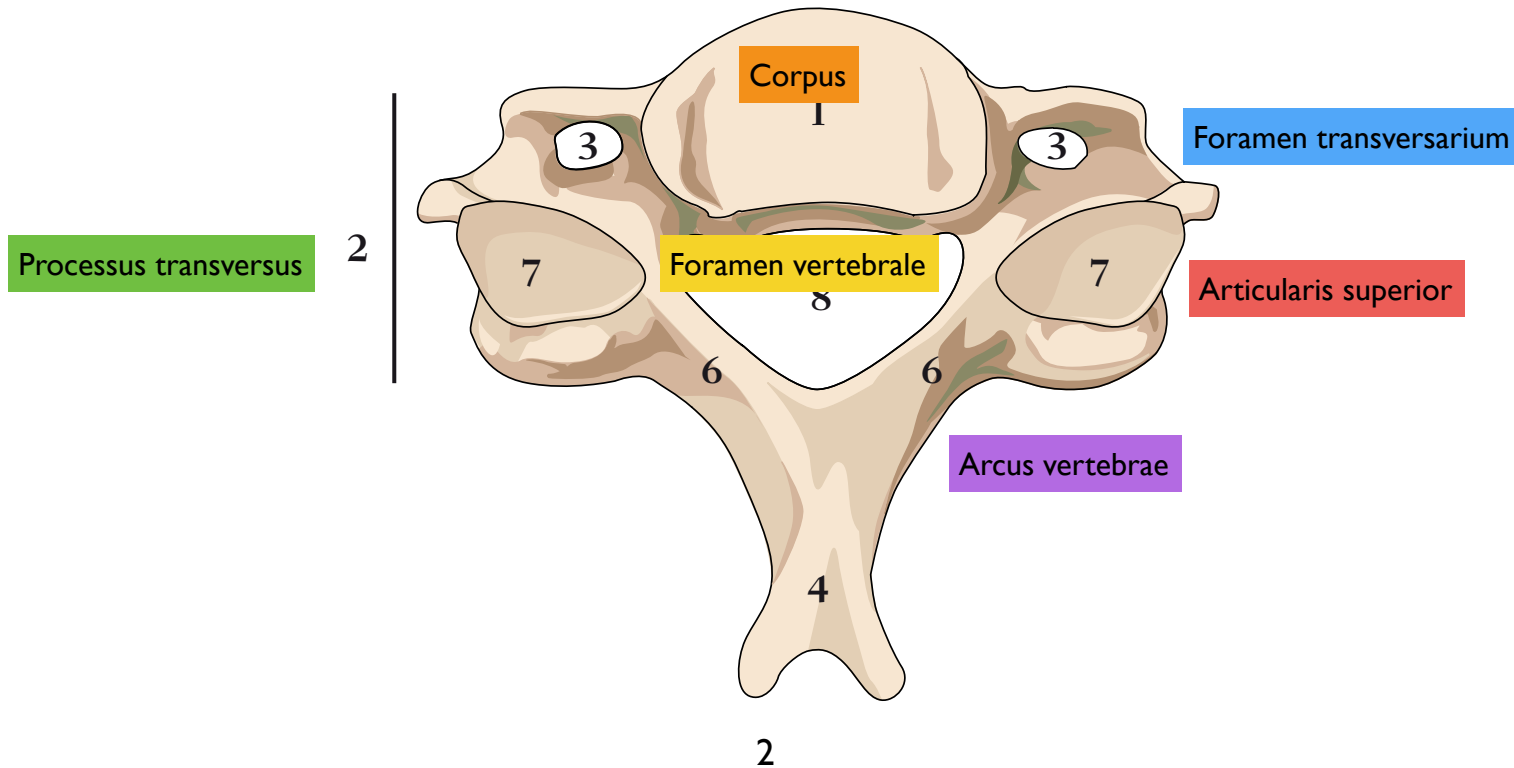

johan@starre.se





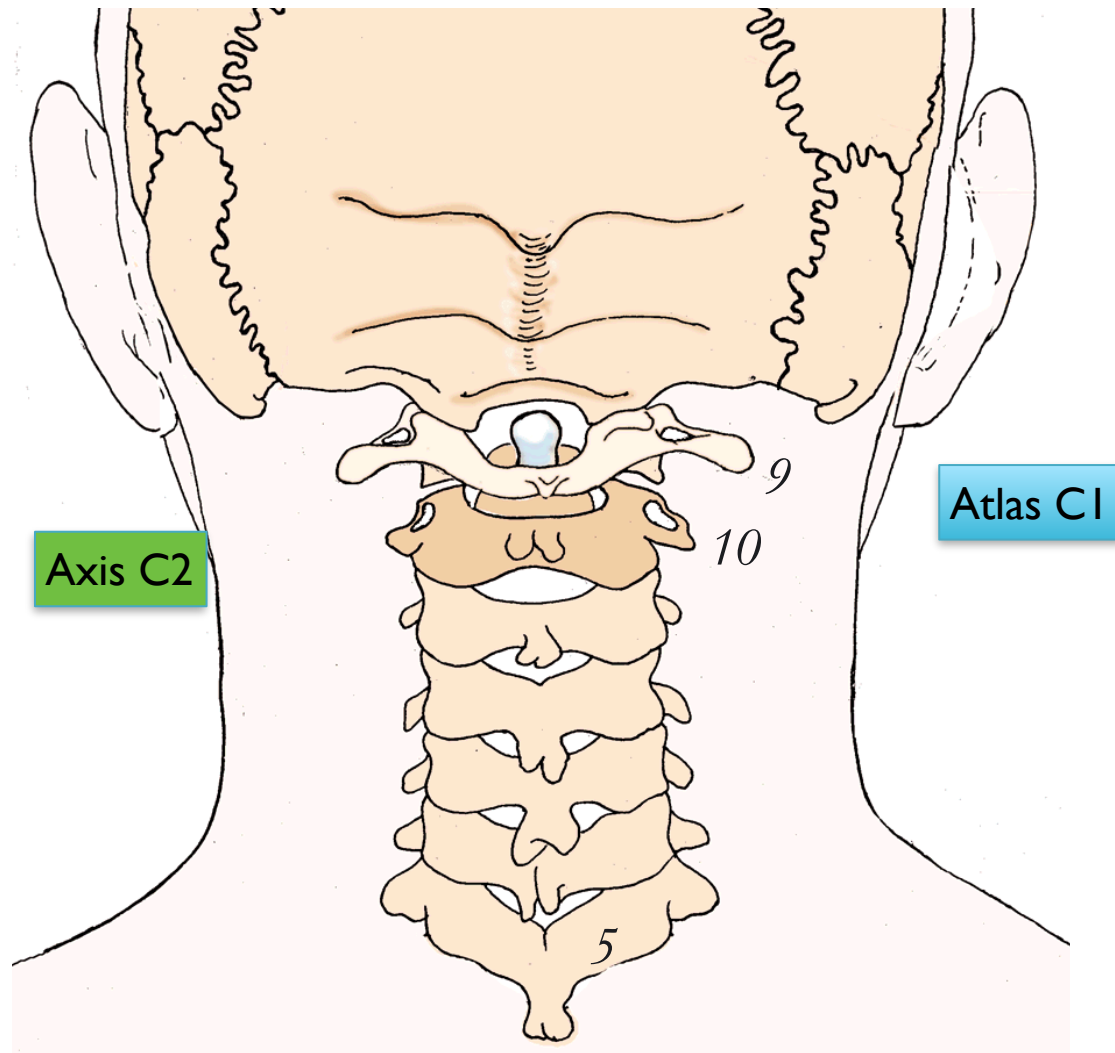

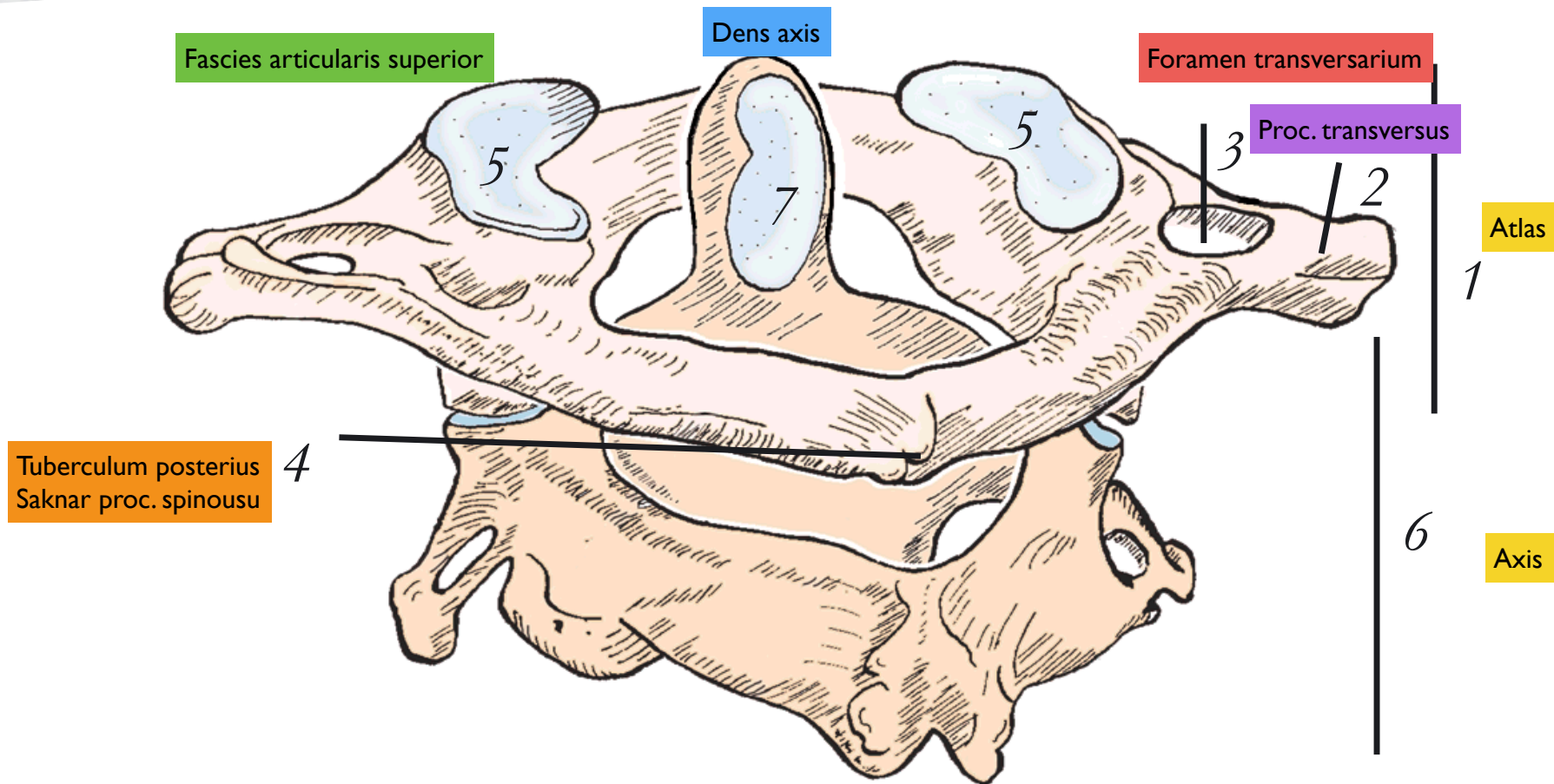

johan@starre.se



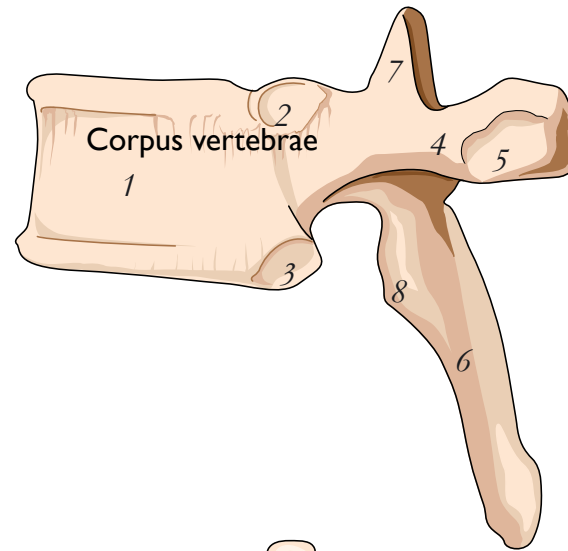

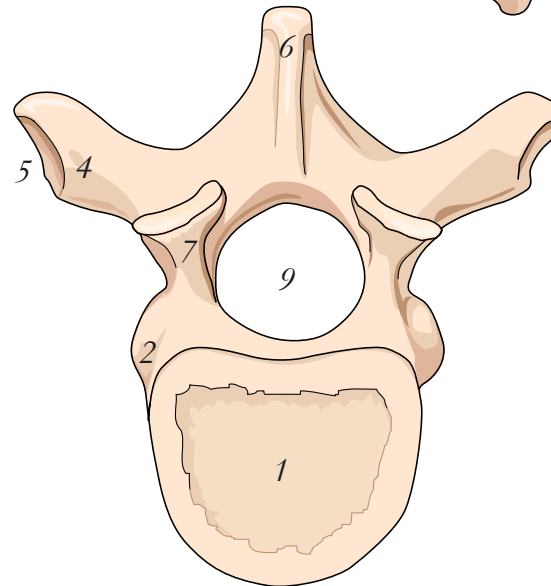

Ländryggraden



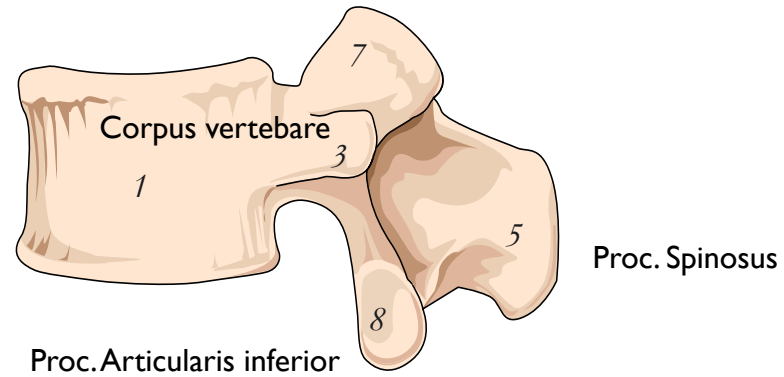

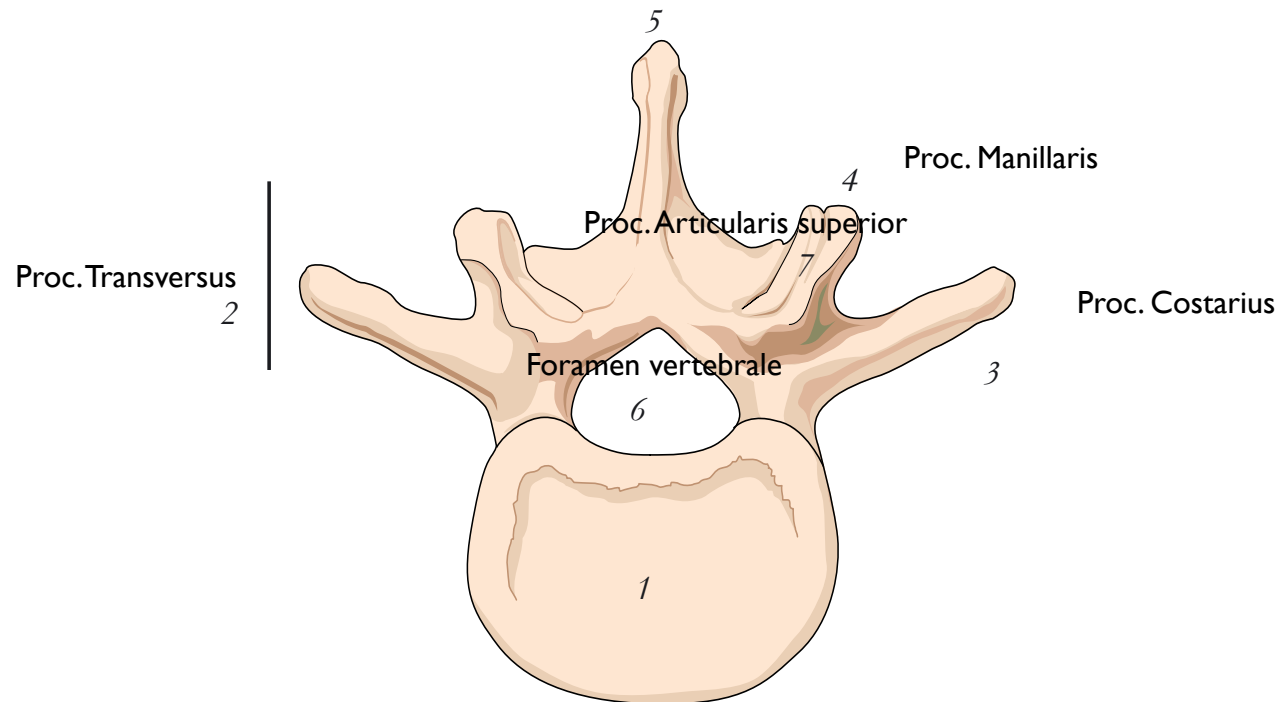

johan@starre.se



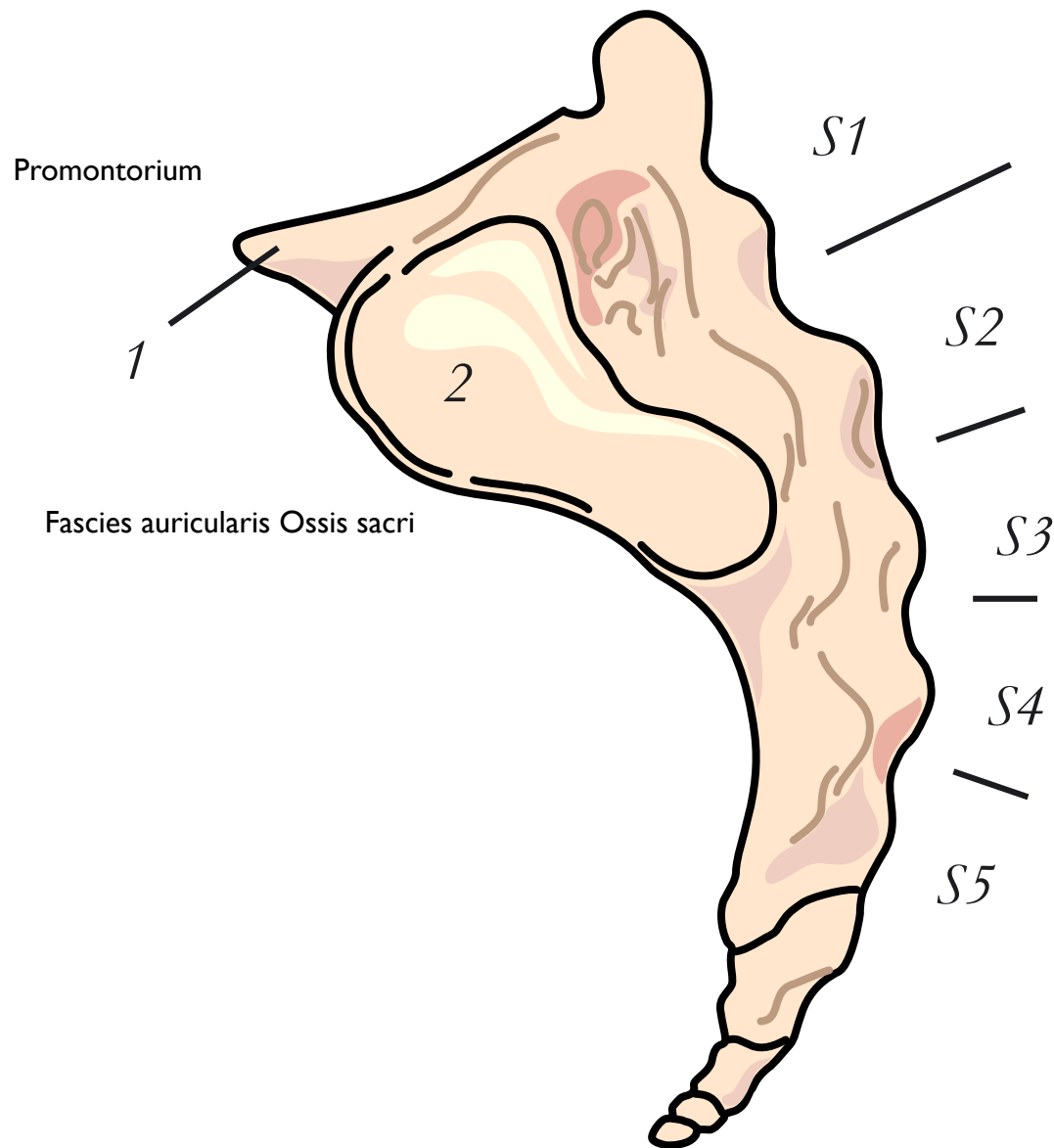



johan@starre.se





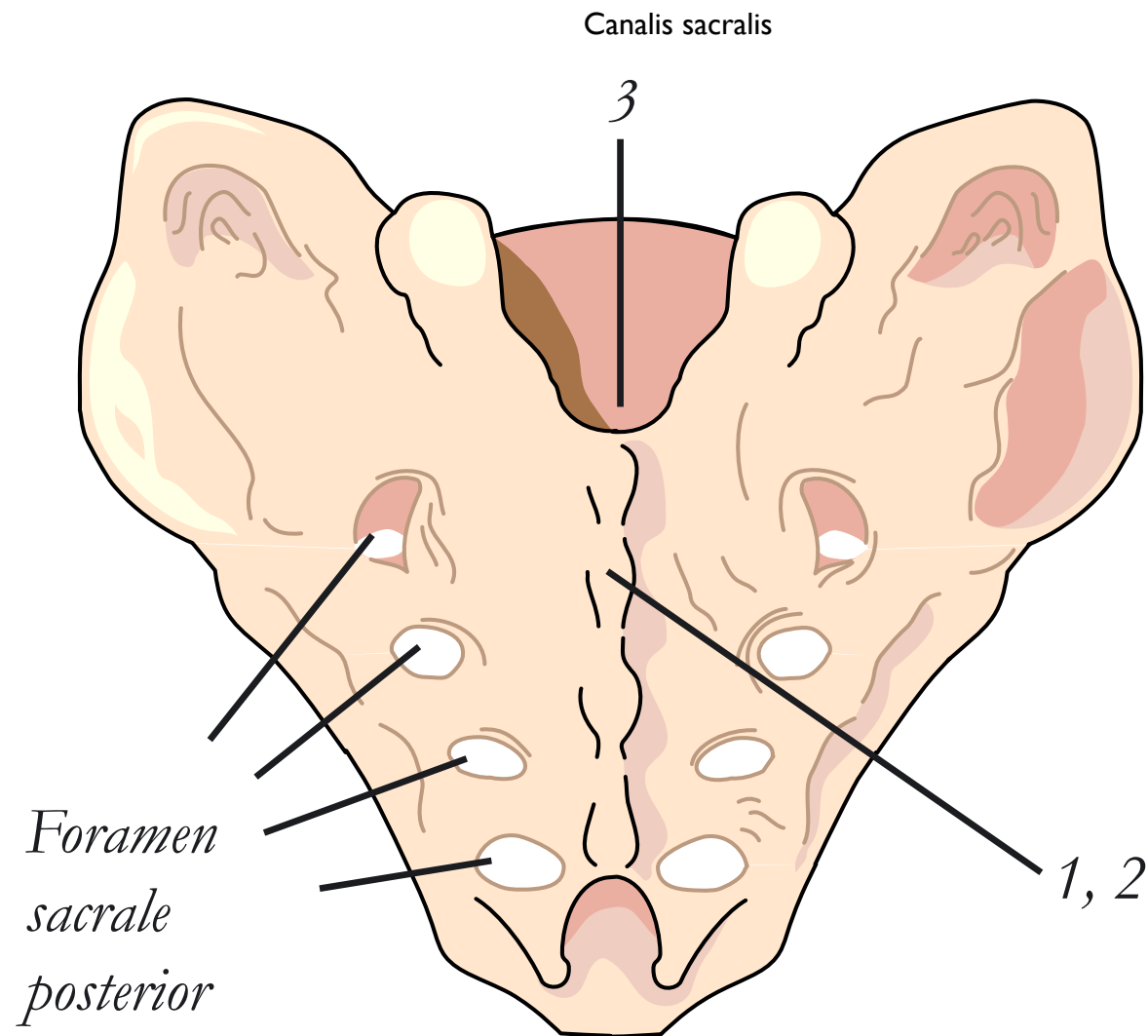

johan@starre.se





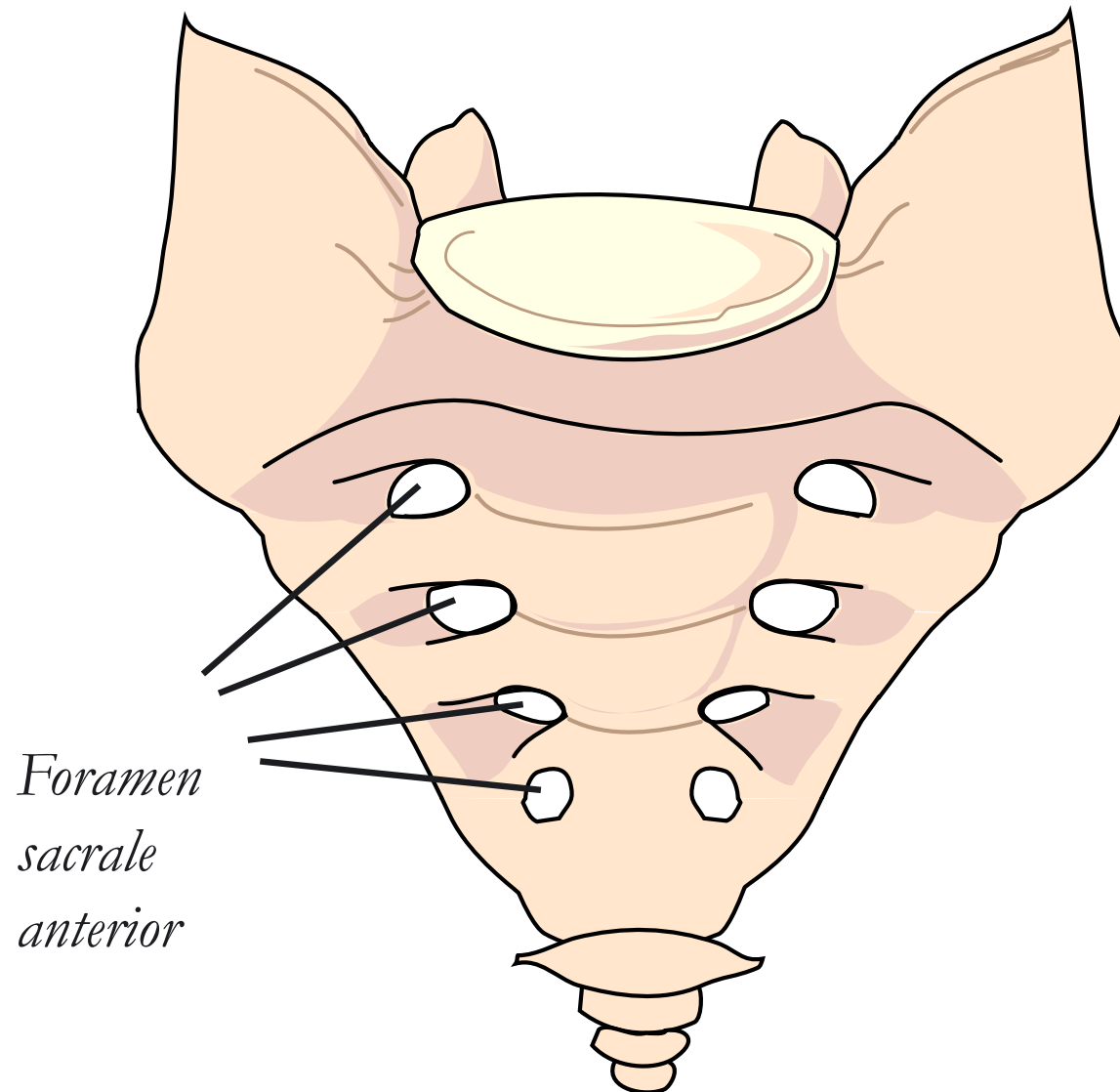

johan@starre.se

Os coccygis/Svanskotan



4-5 svanskotor som förbenas och bildar ett ben

johan@starre.se





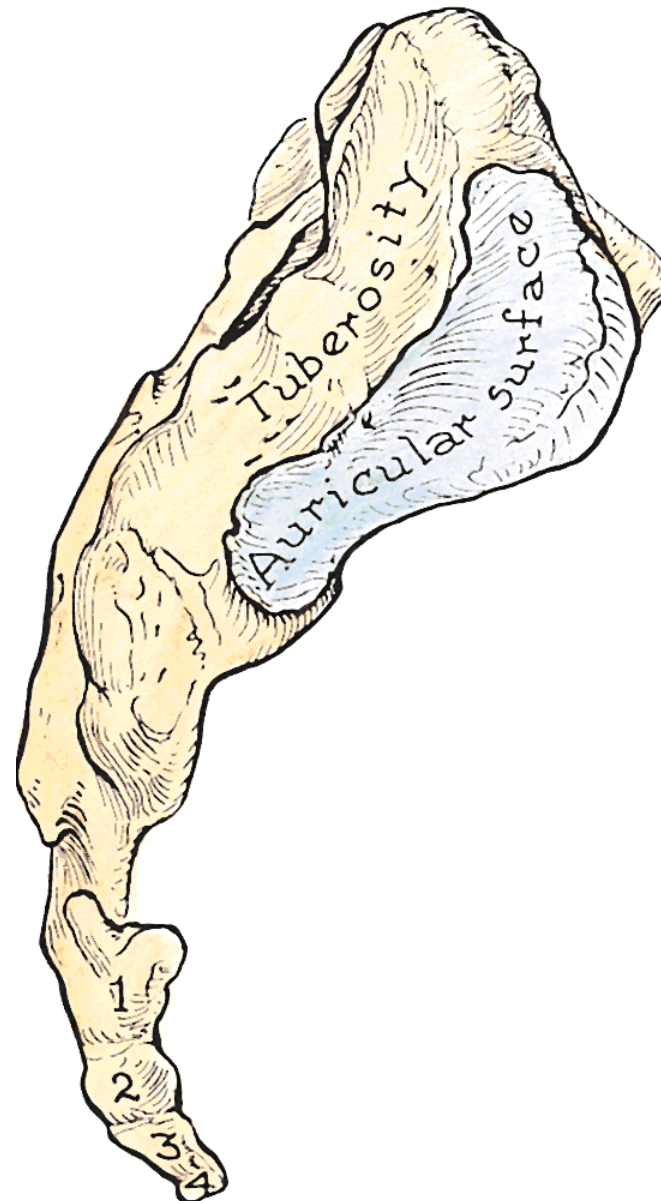



johan@starre.se





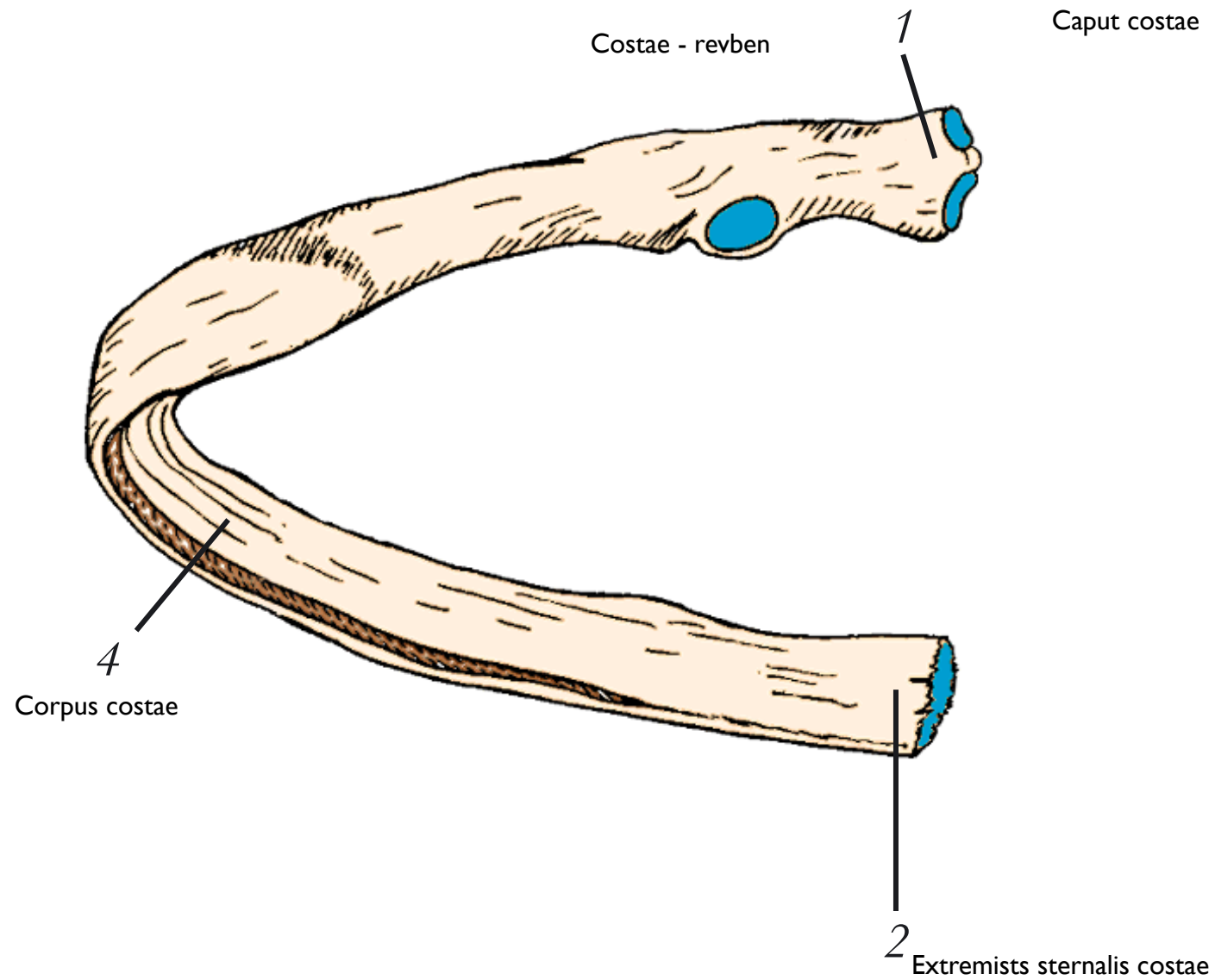

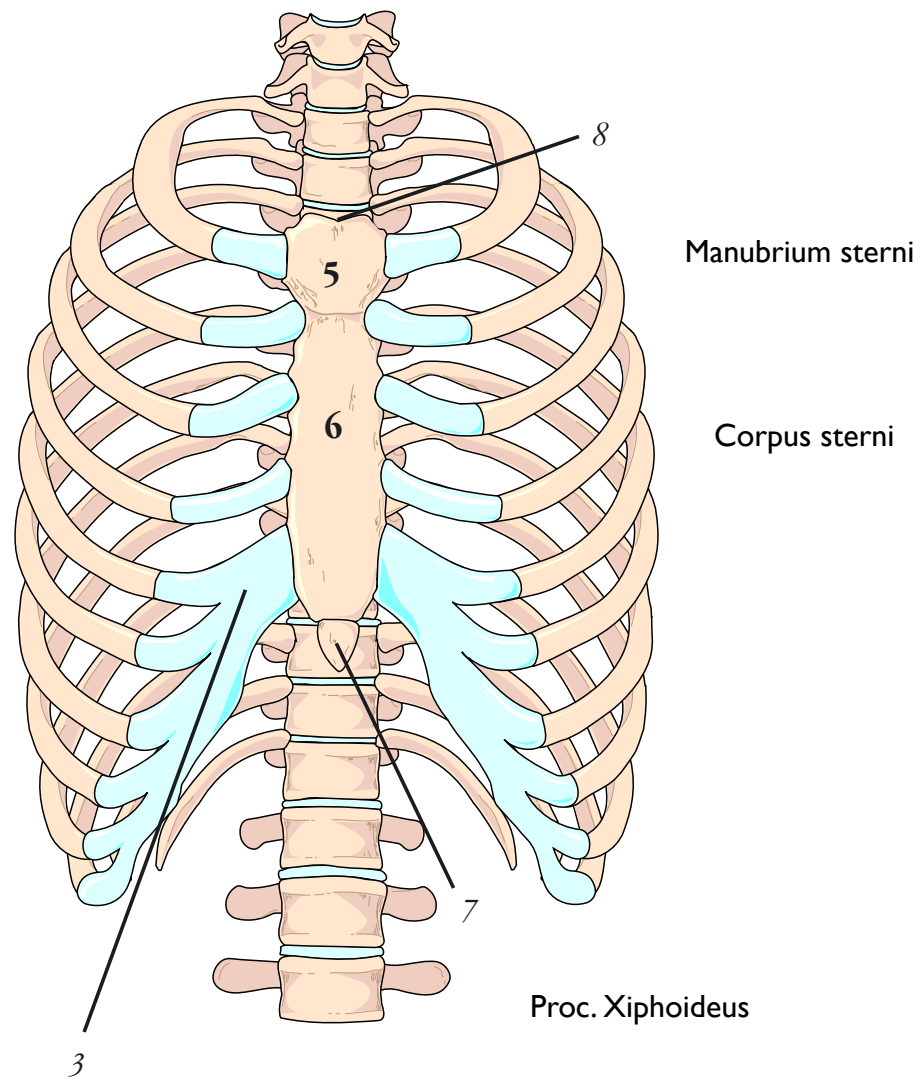

Neurocranium



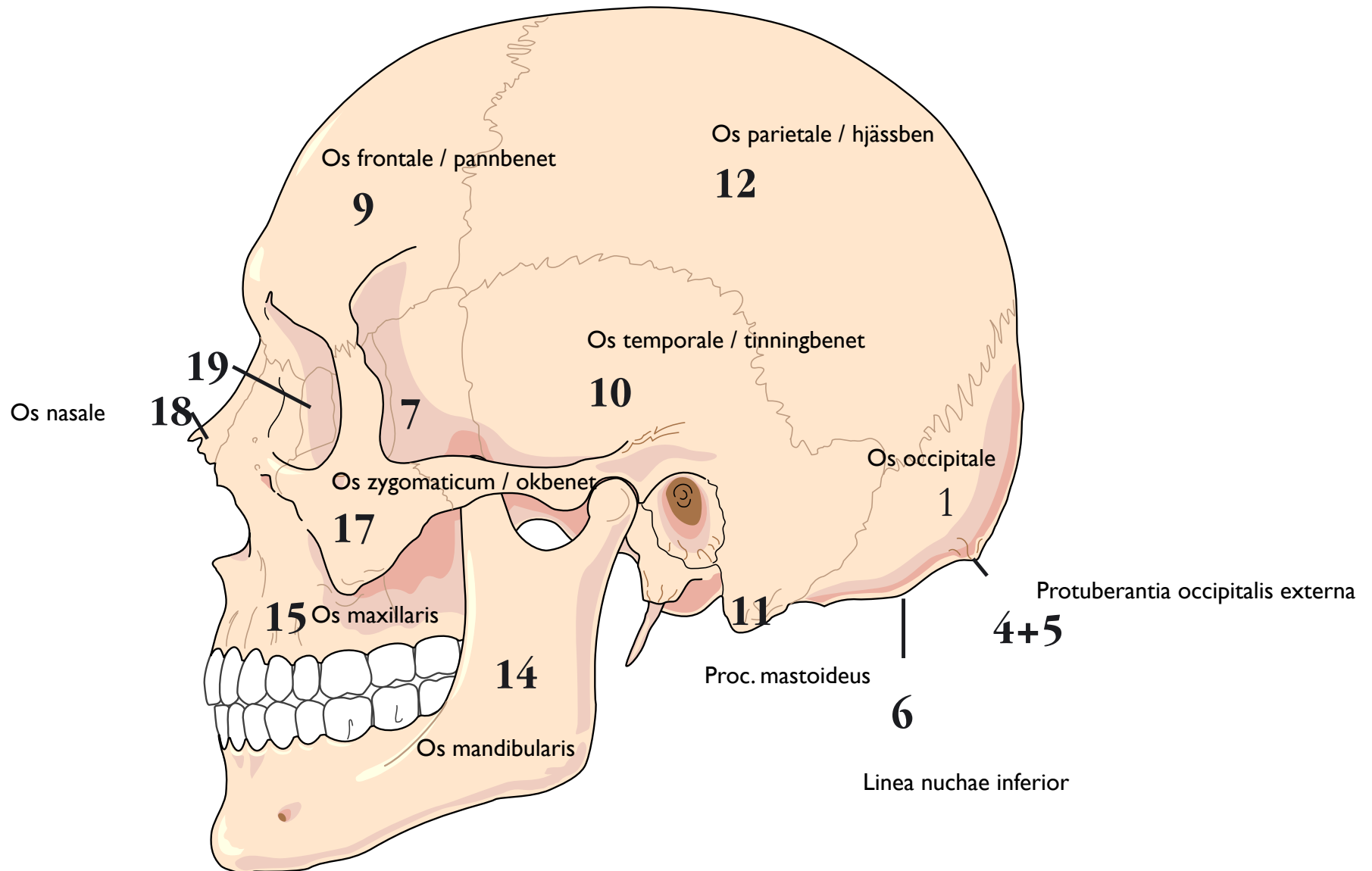

johan@starre.se





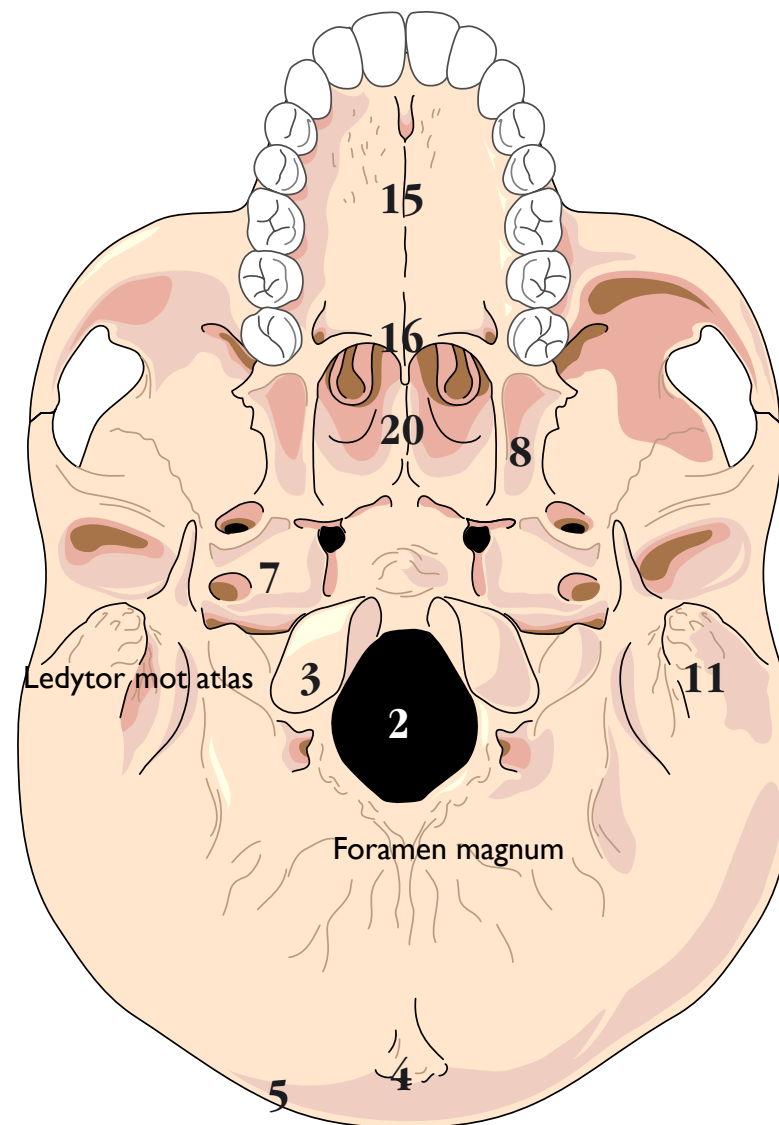



johan@starre.se



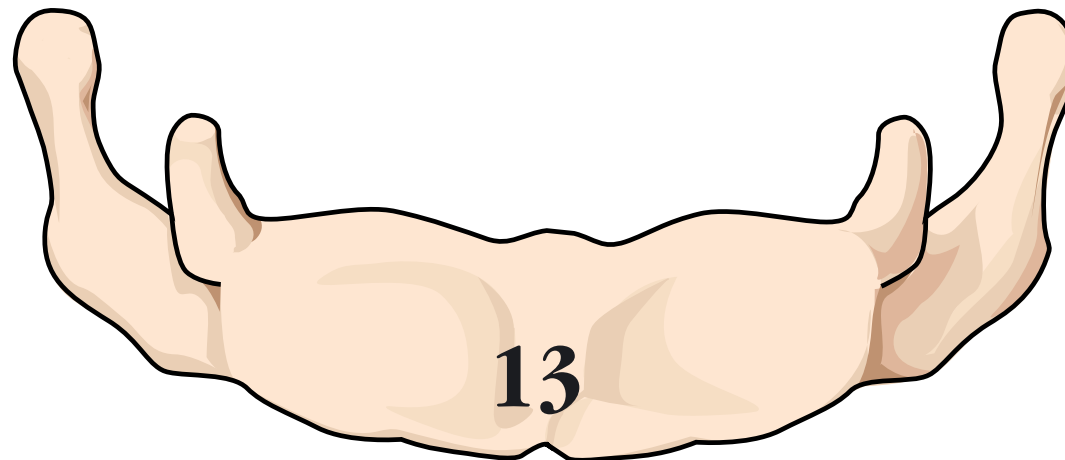

Os hyoideum / tungbenet





johan@starre.se





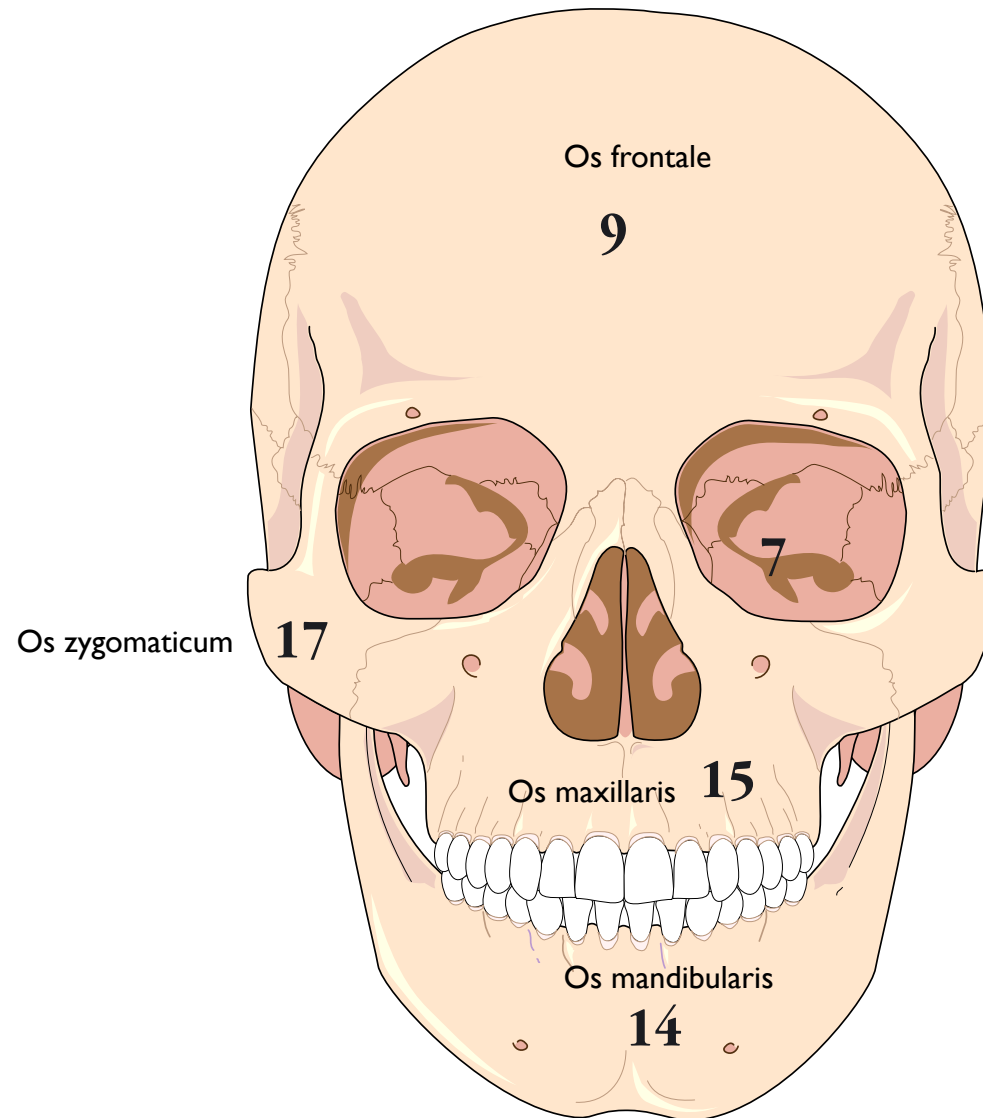



Os parietale / hjässbenet

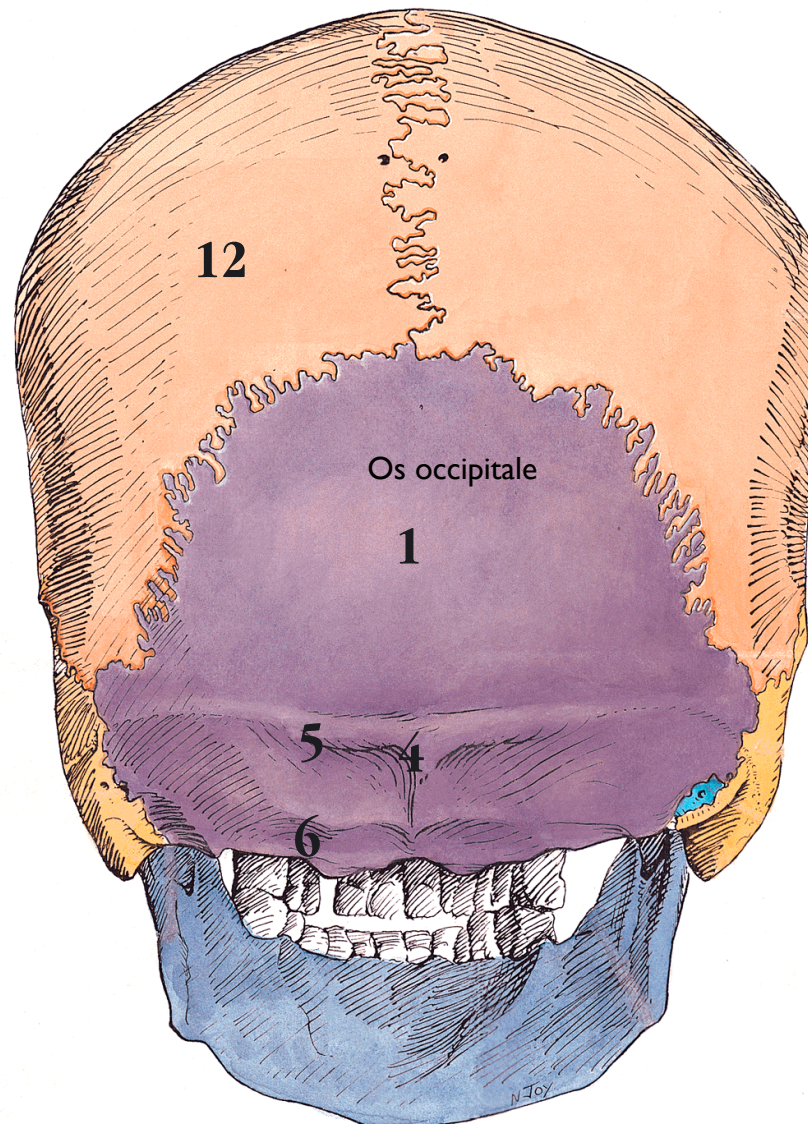



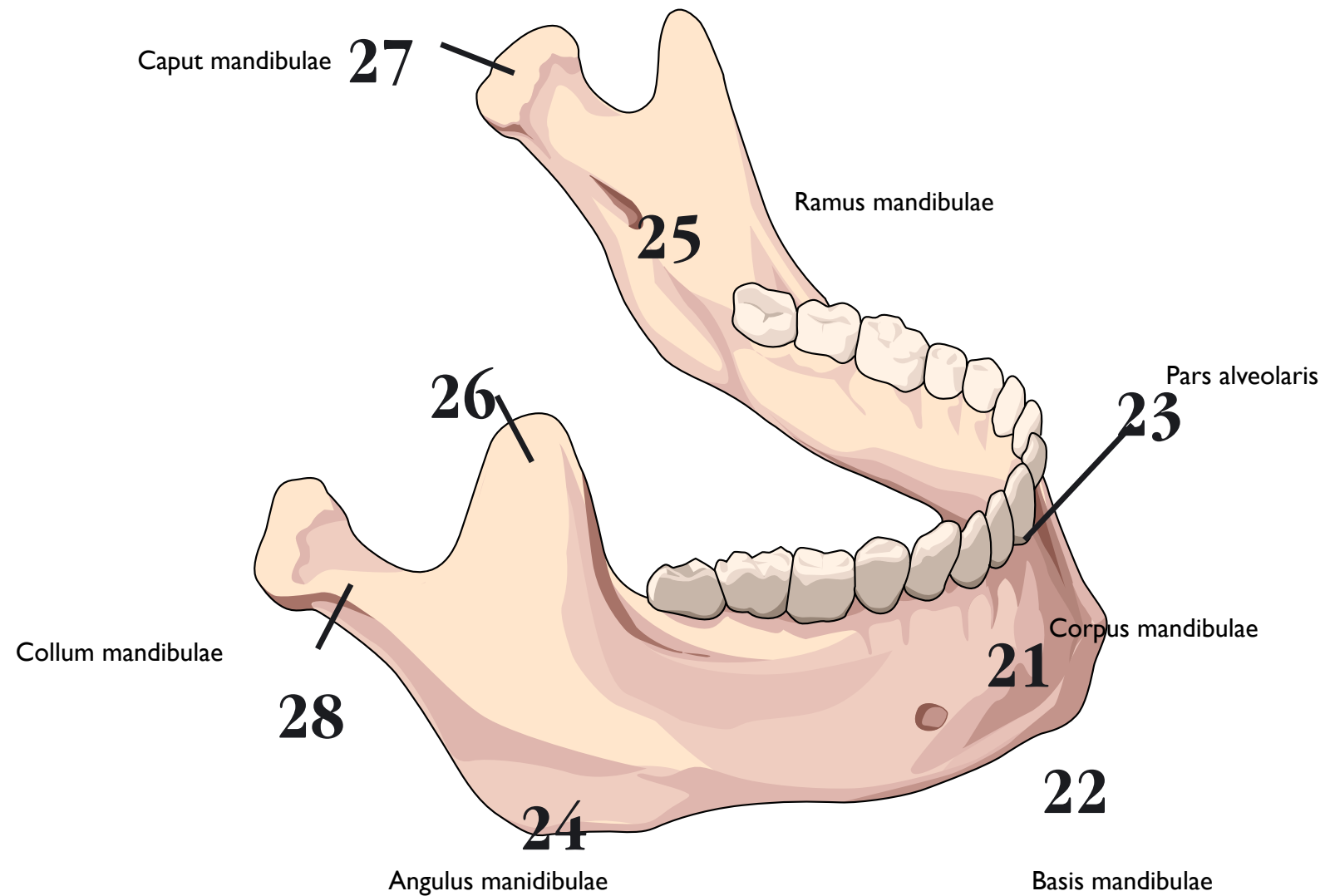





johan@starre.se

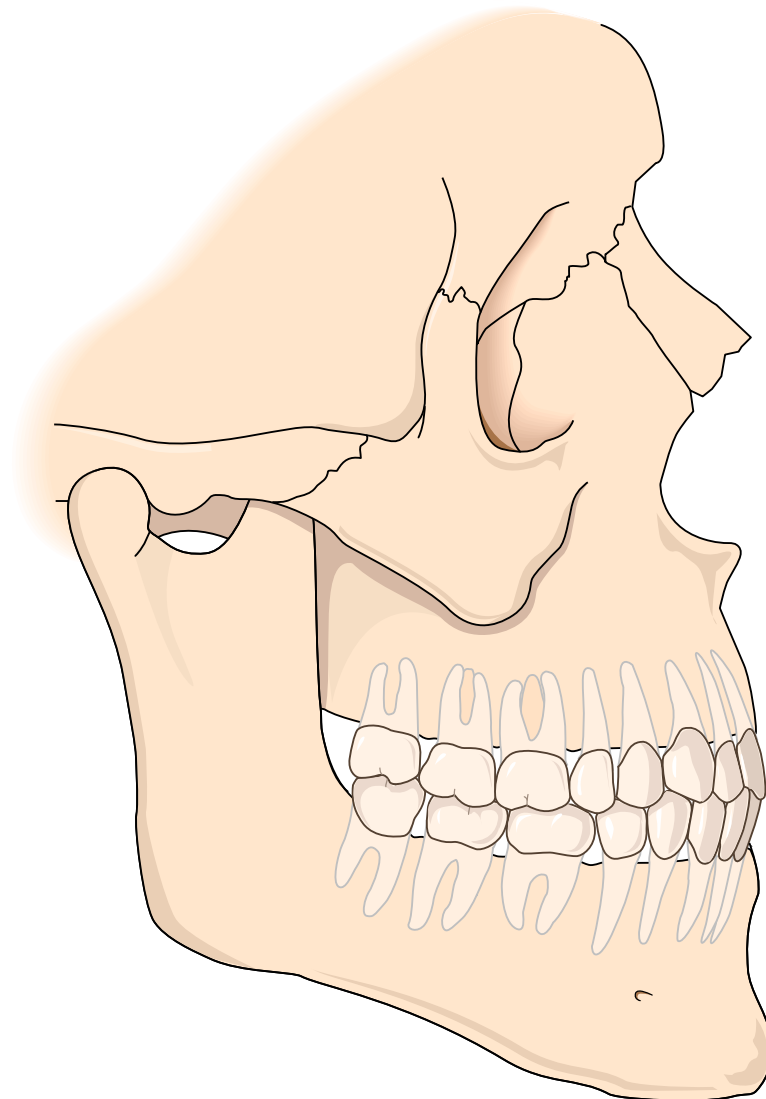



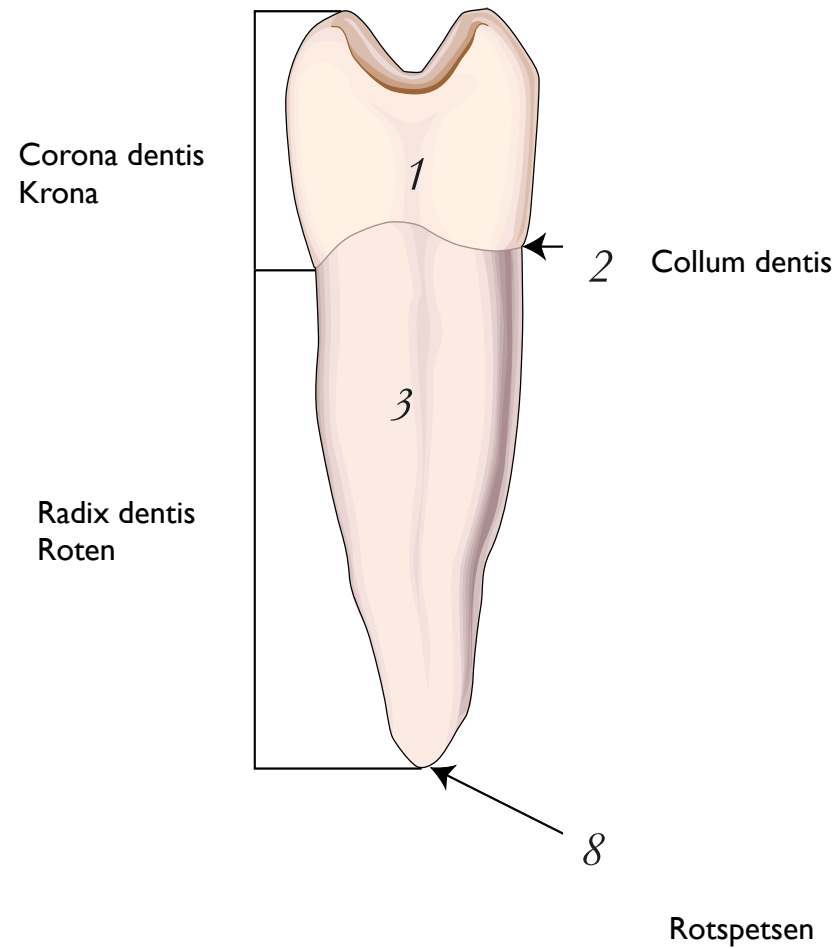





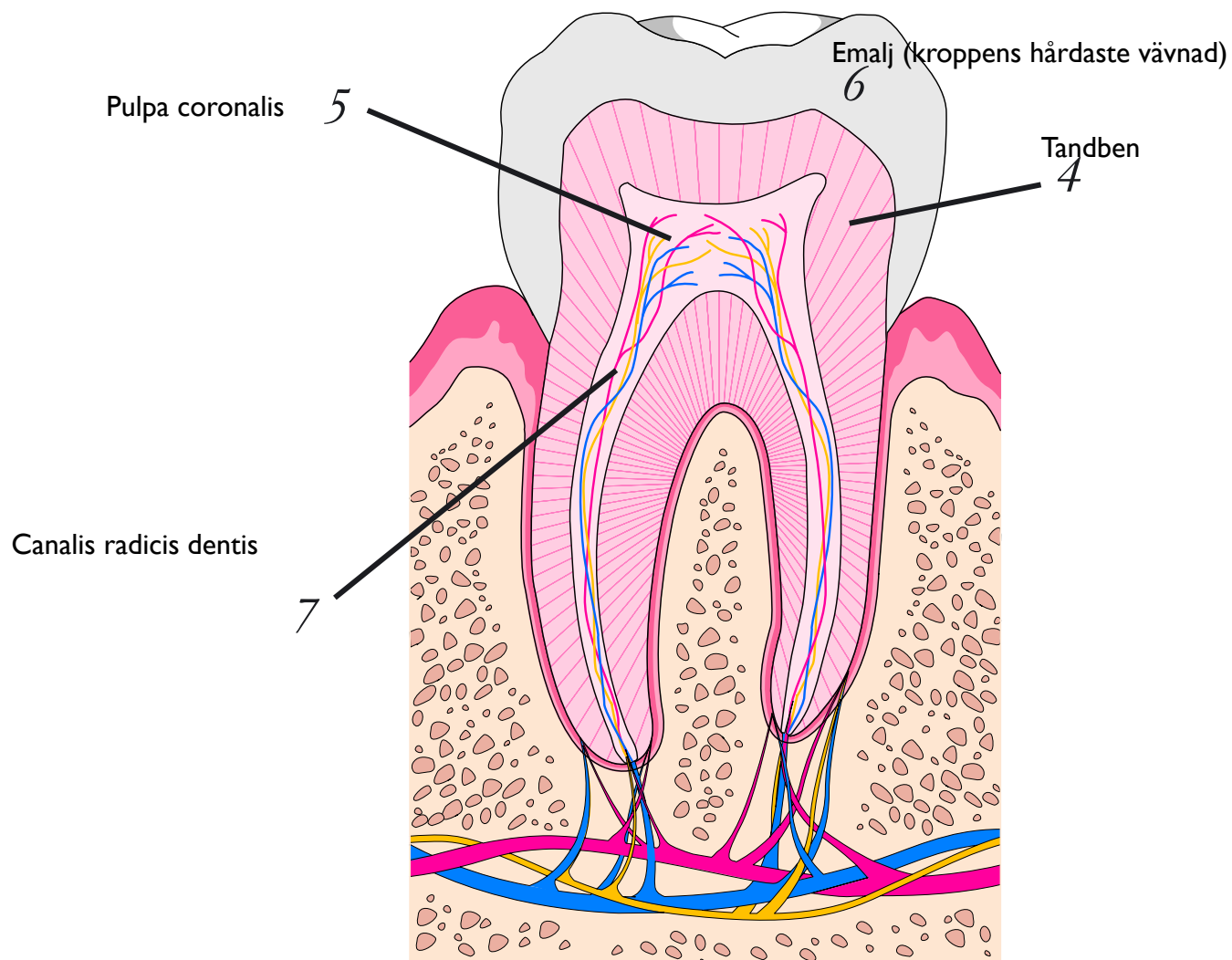

johan@starre.se

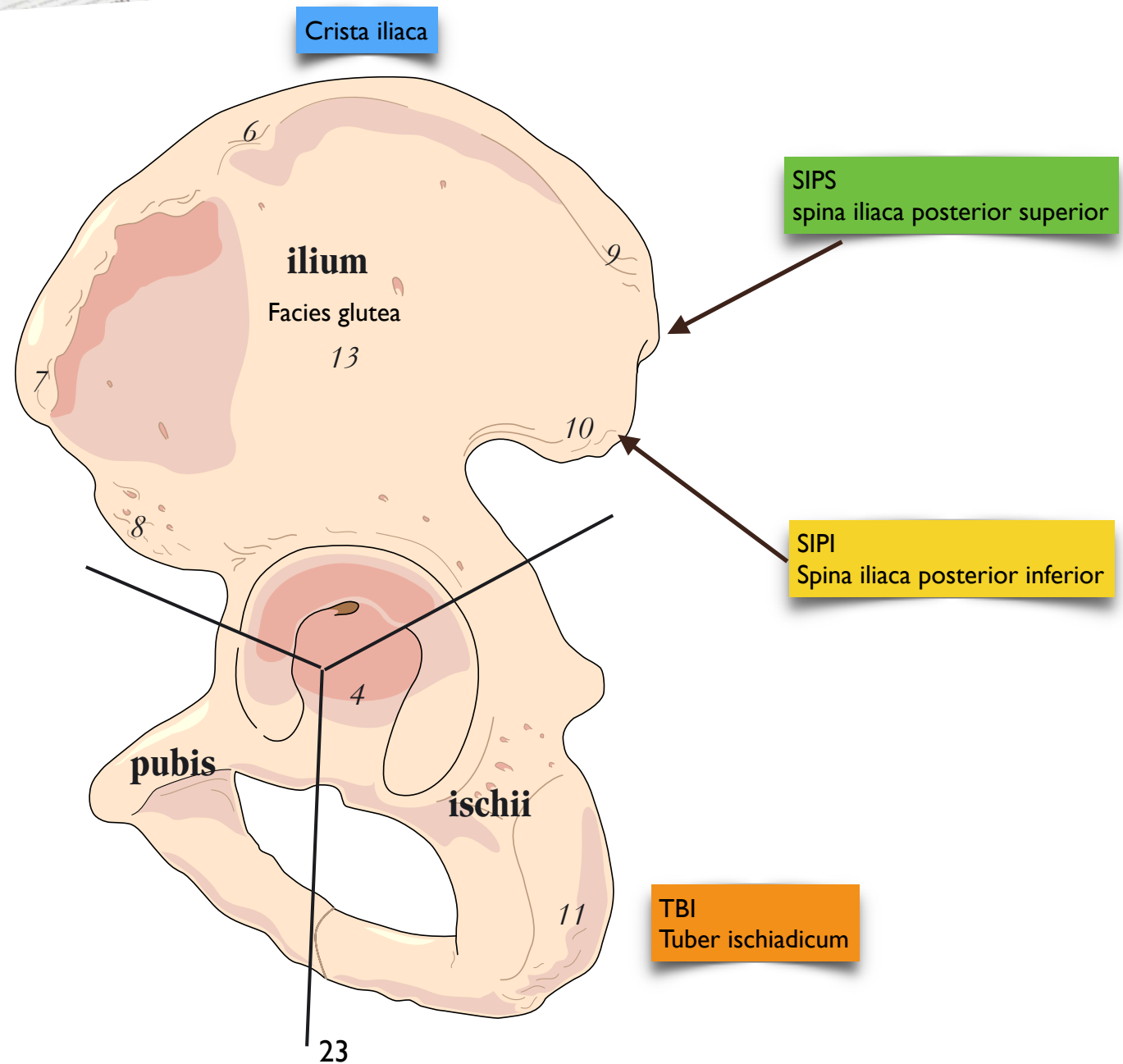

johan@starre.se

OS COXAE - HÖFTBEN

- OS ILIUM
- OS PUBIS
- OS ISCHII



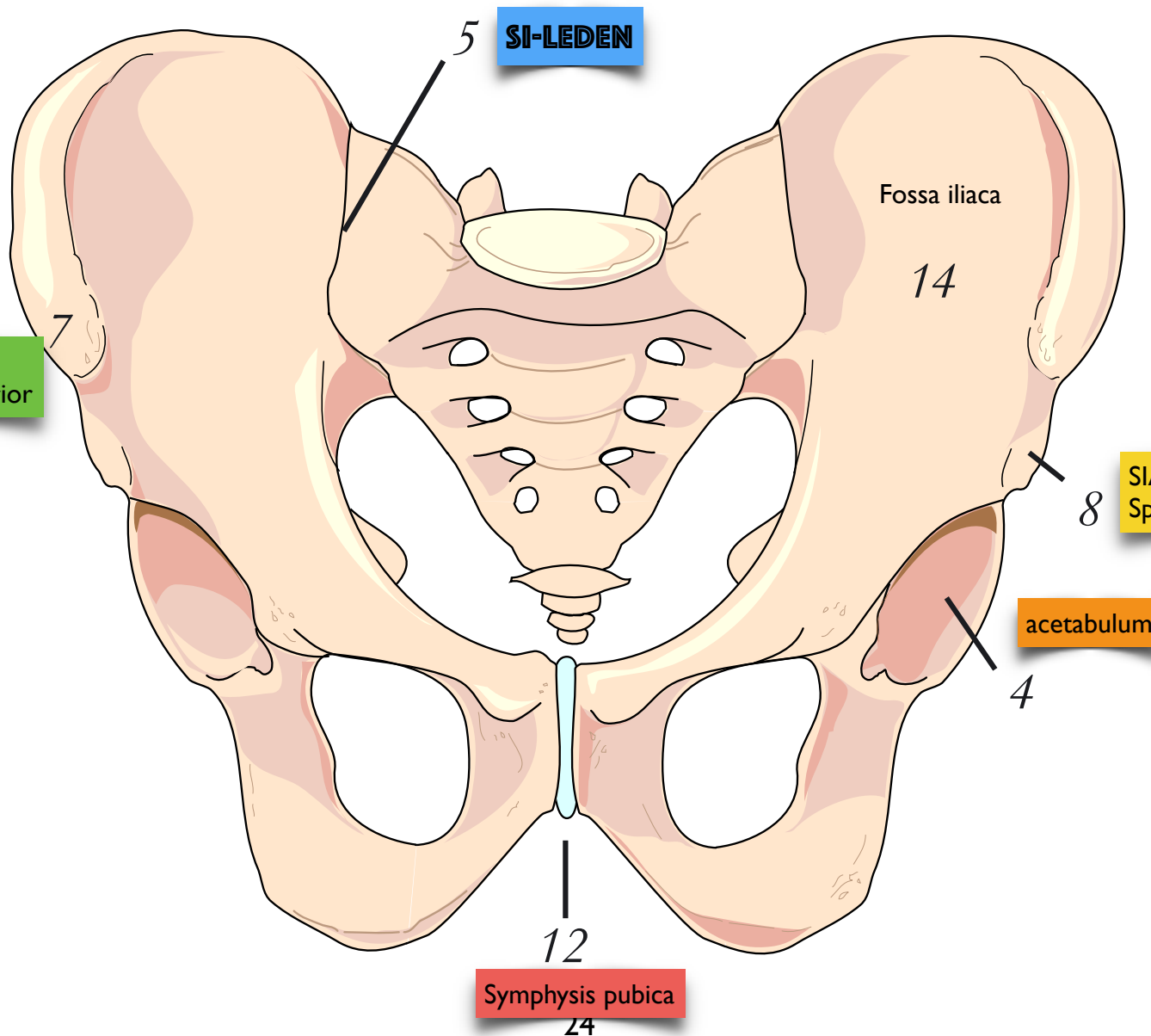

5 SI-LEDEN

Fossa iliaca

14

7 SIAS
Spina iliaca anterior superior

8 SIAI
Spina iliaca anterior inferior

4 acetabulum

12
Symphysis pubica

24



johan@starre.se





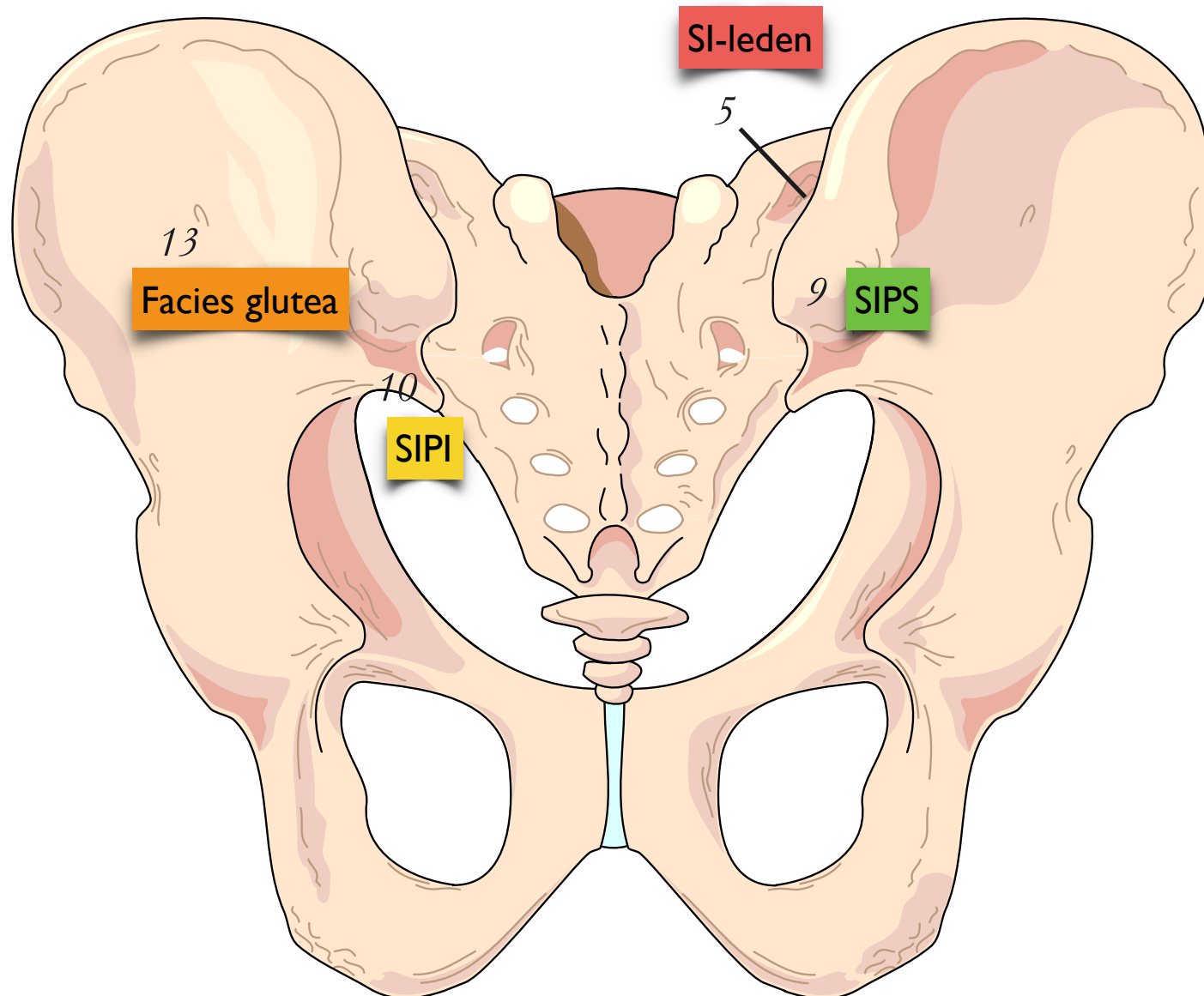



johan@starre.se



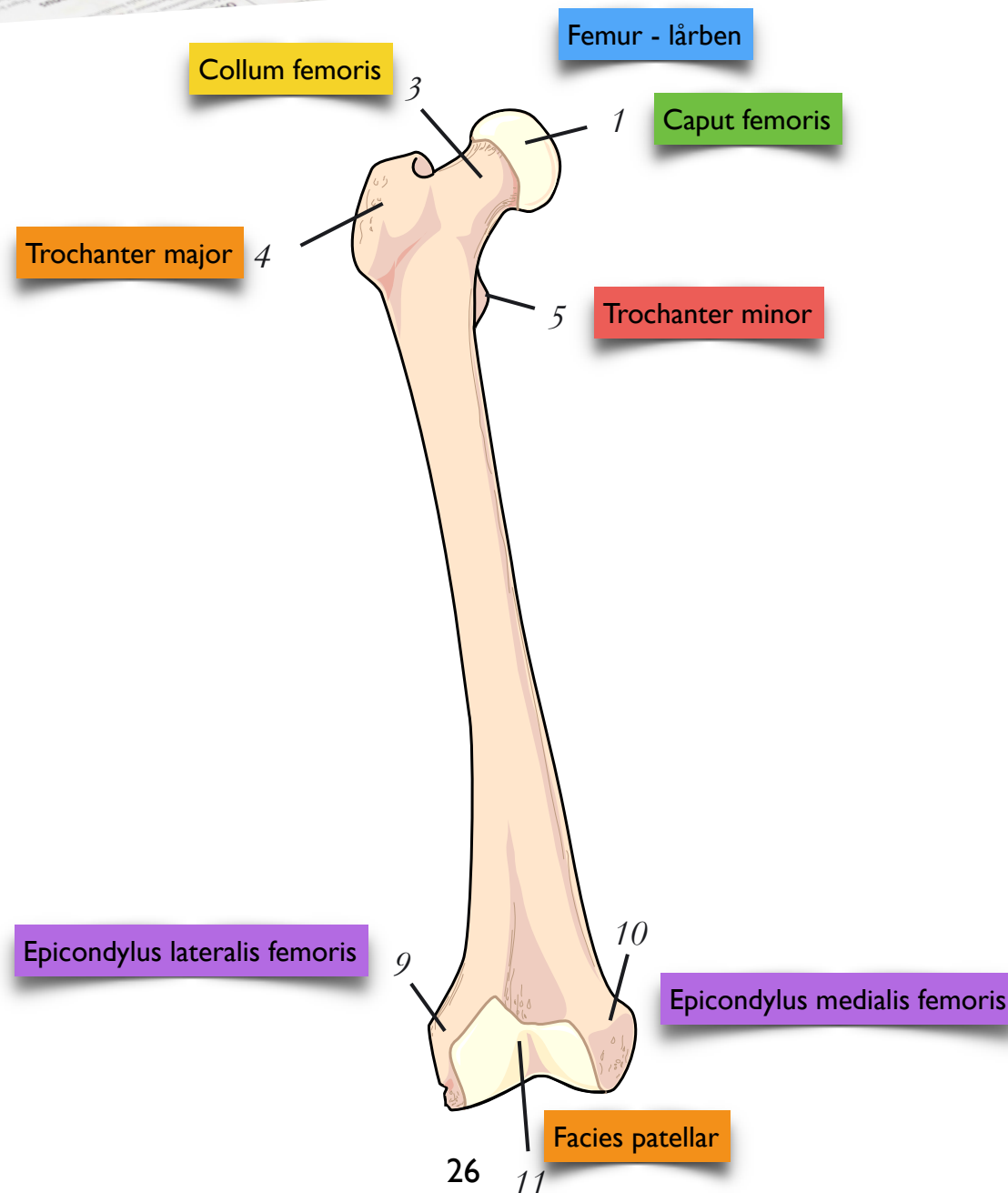

johan@starre.se

Fovea capitis femoris
Grop i femur med plats för ligament och a.

Caput femoris

Collum femoris

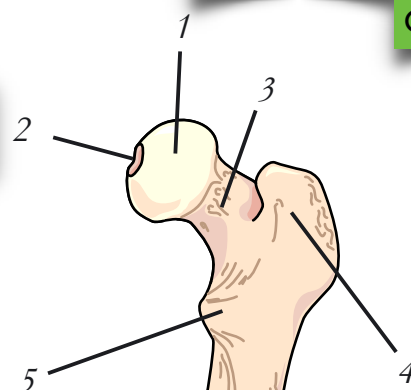

Linea aspera

Epicondyl

Condylus medialis femoris

Condylus lateralis femoris



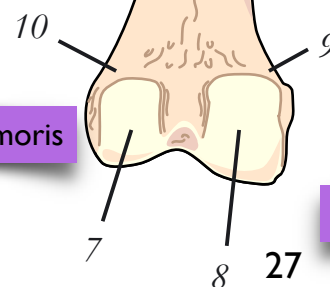



johan@starre.se

Basis patellae

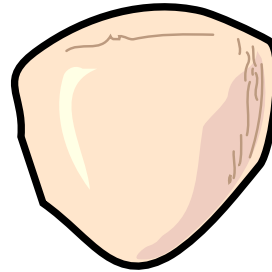

Apex patellae





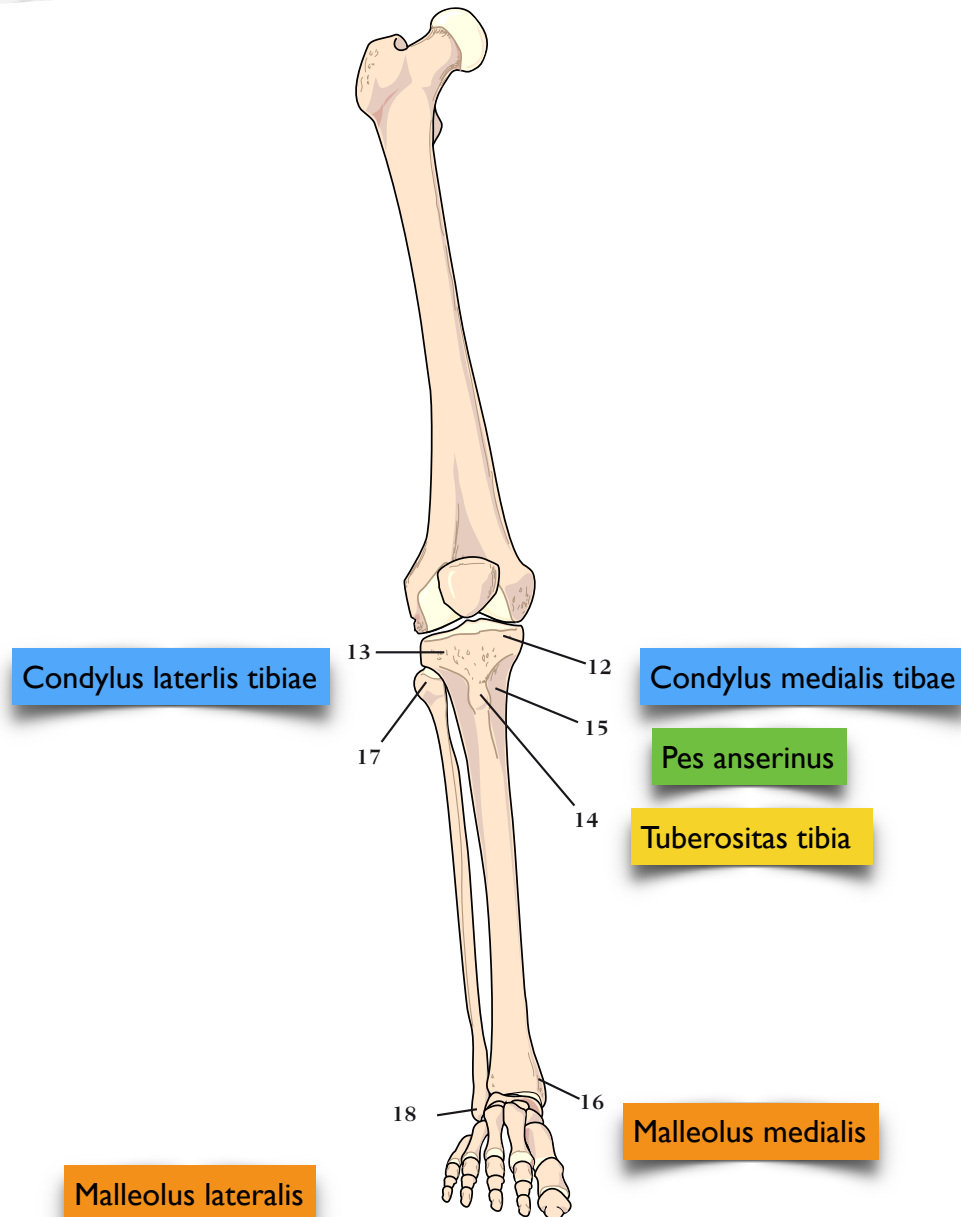





johan@starre.se





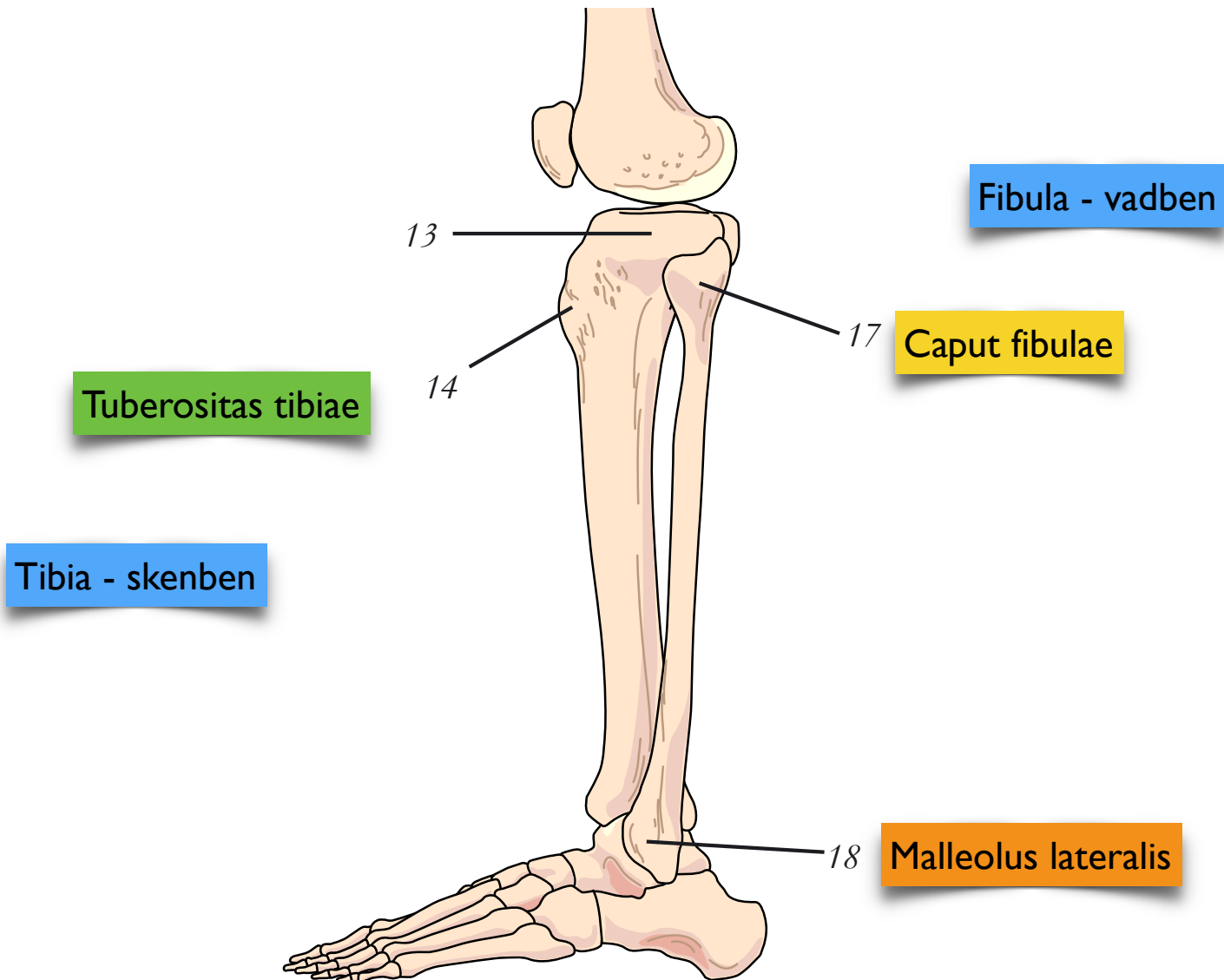

johan@starre.se

Hallux - stortå

Falanger

Os pedis - fotens ben

Ossa metatarsalia

Ossa cuneiformia
Mediale, intermedium, laterale

Os naviculare

Tuberositas ossi navicularis

Tuberositas Ossis metatarsalia 5

Os cuboideum

Trochlea tali
Ledyta mot tibia

Os calcaneus

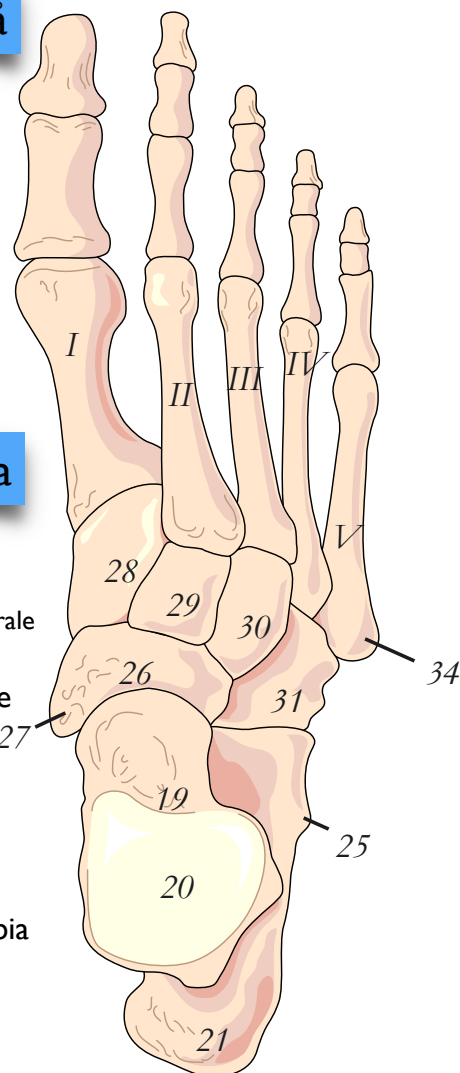



johan@starre.se

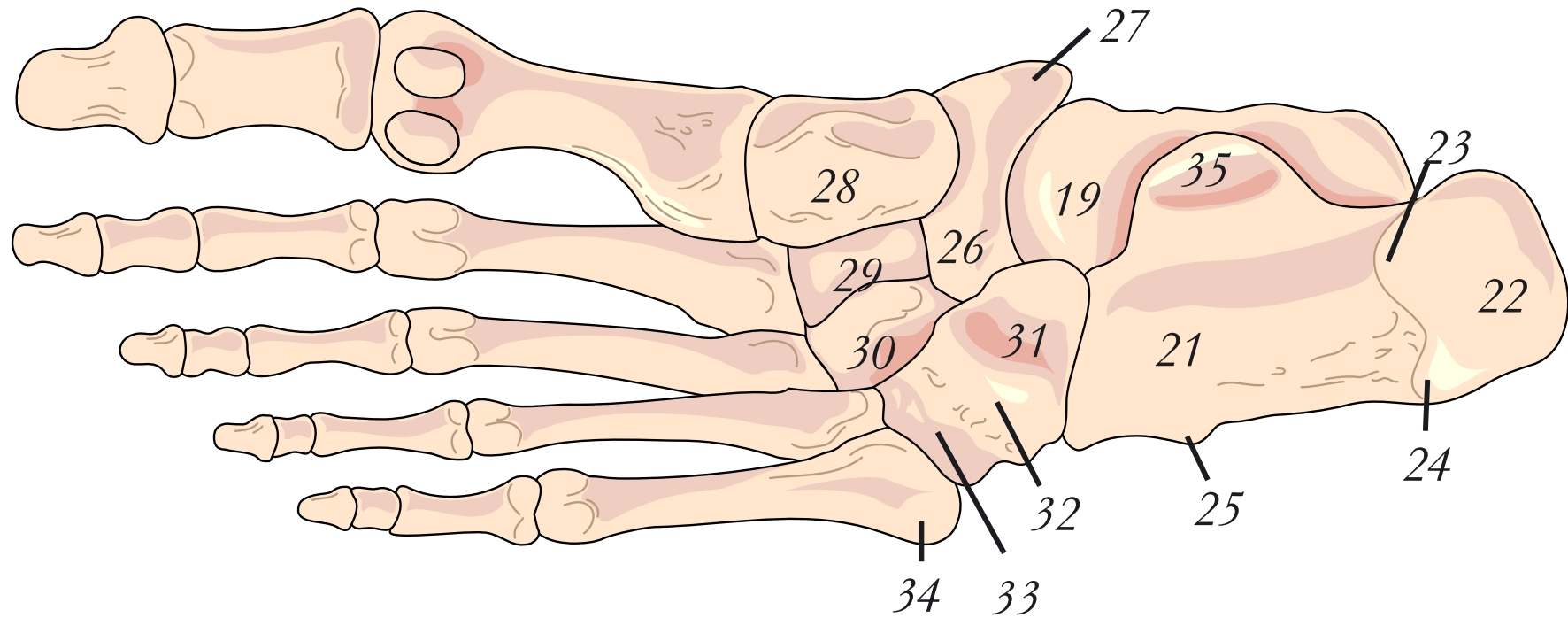



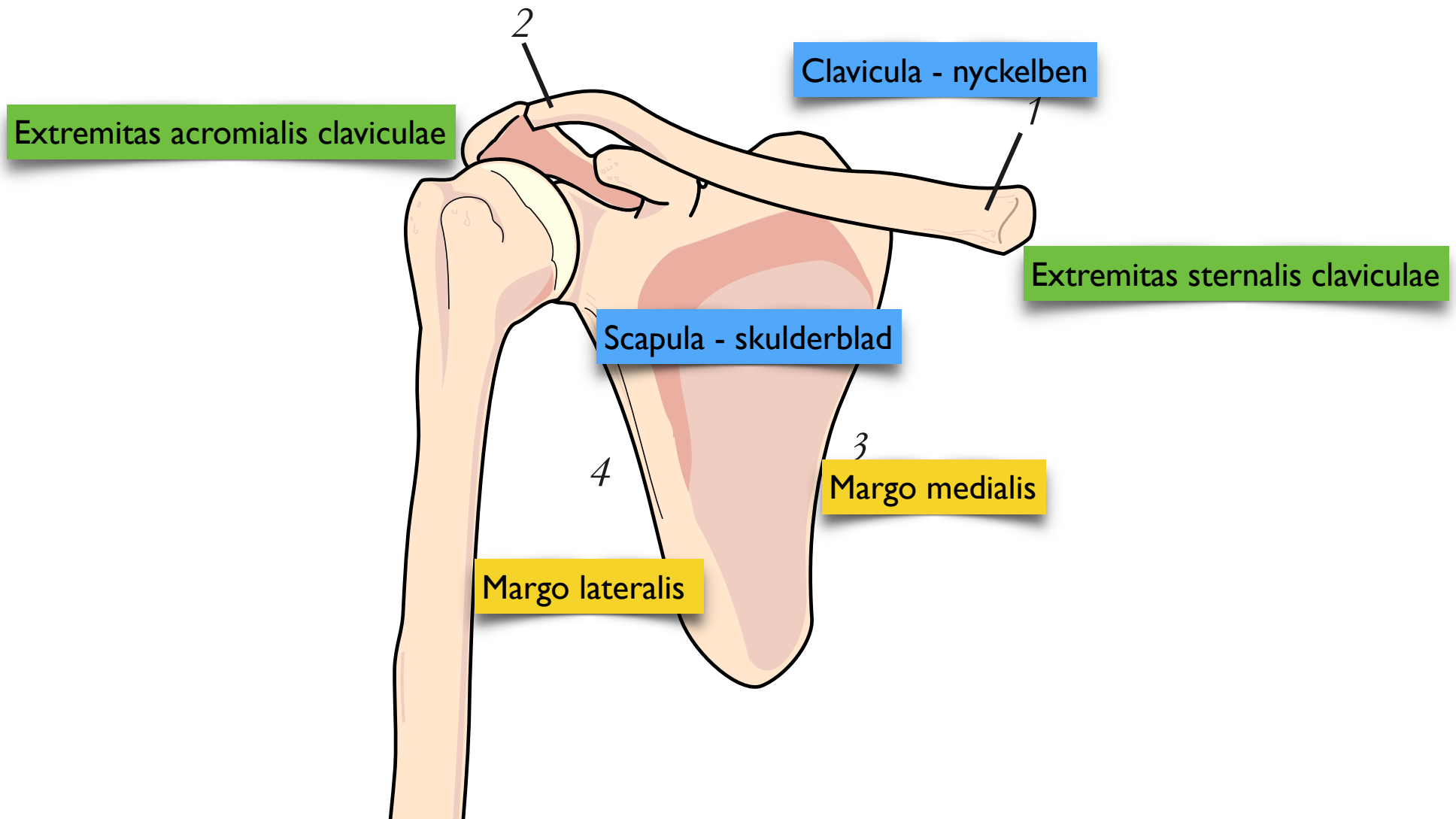



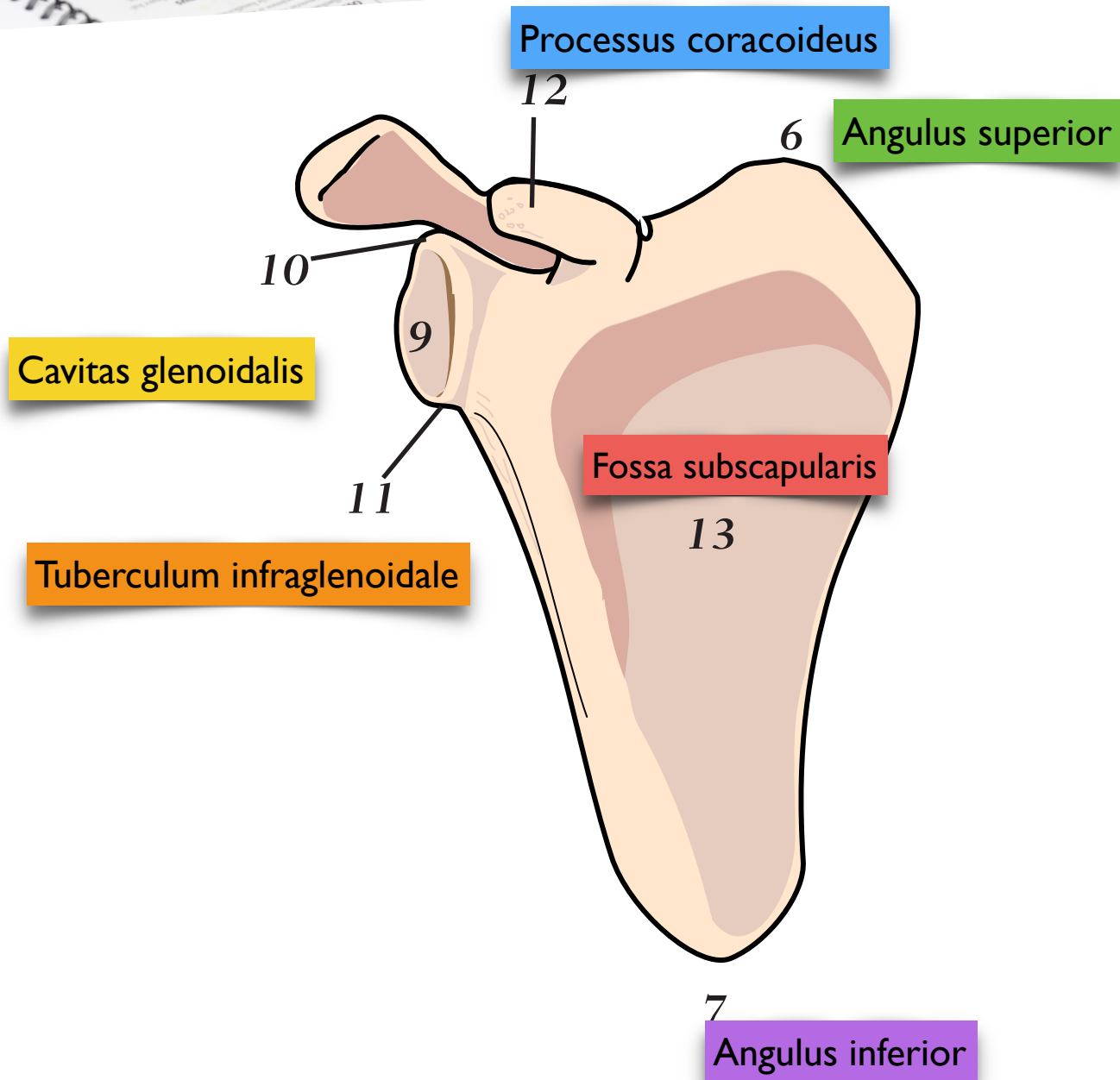





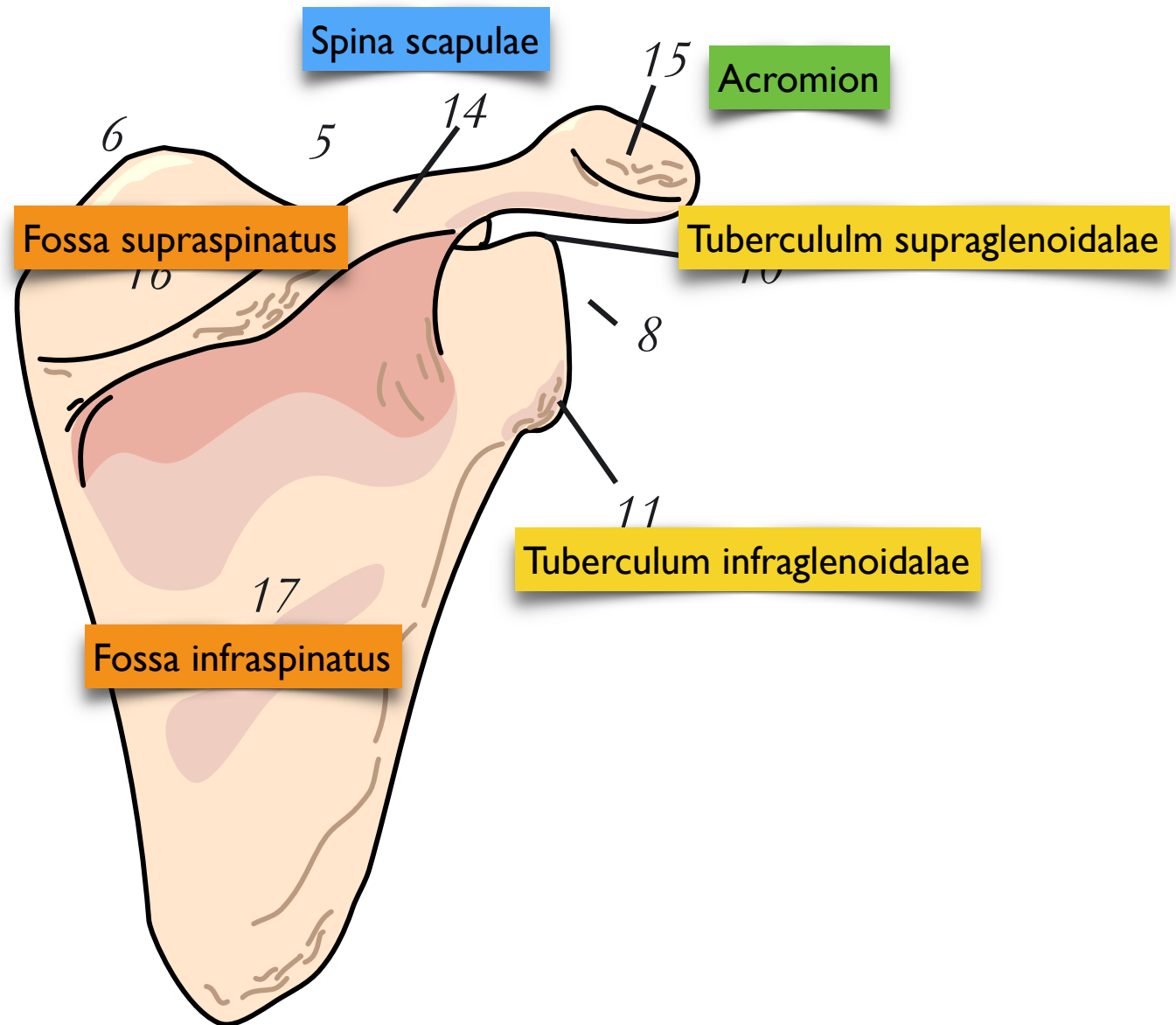

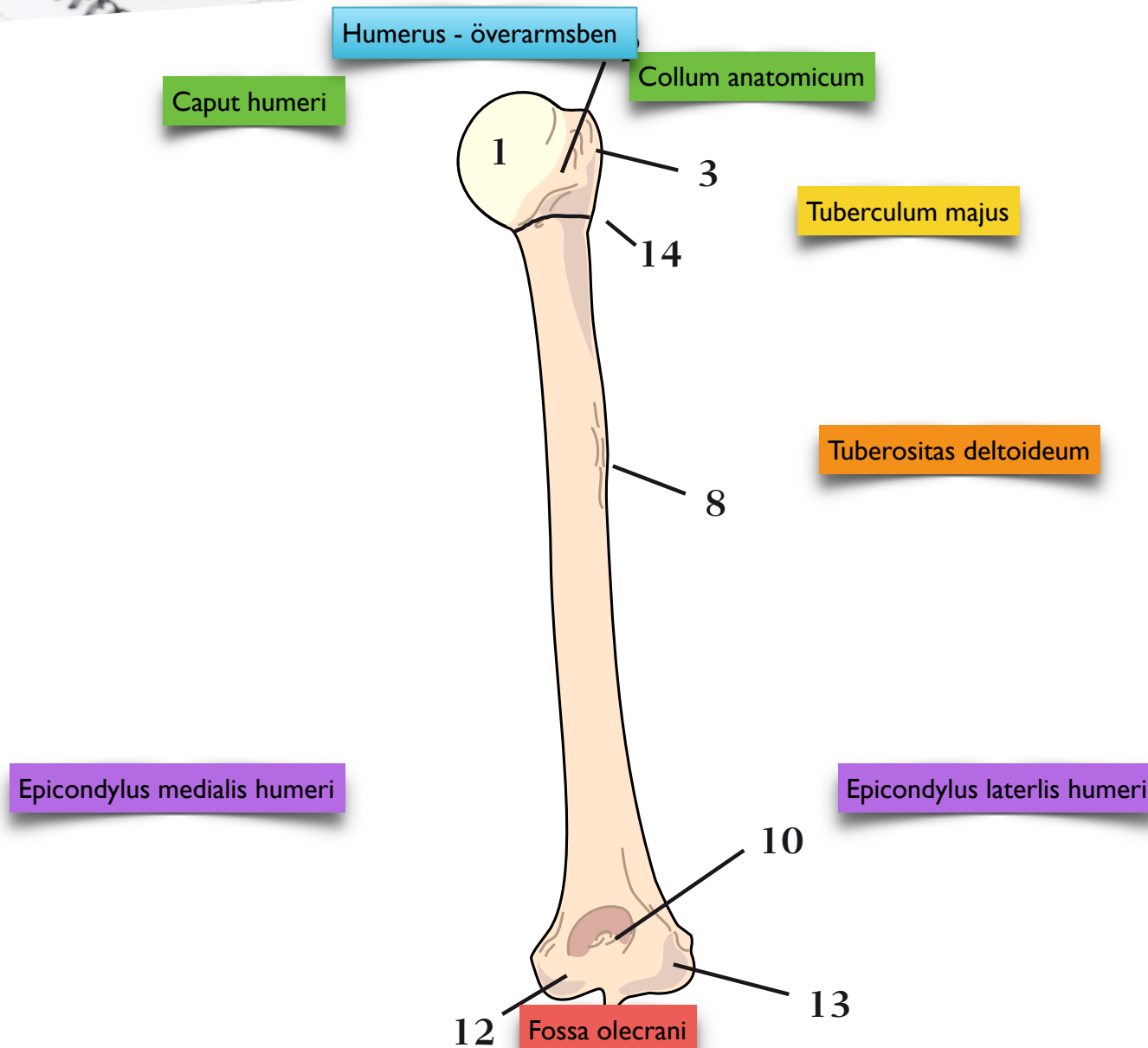

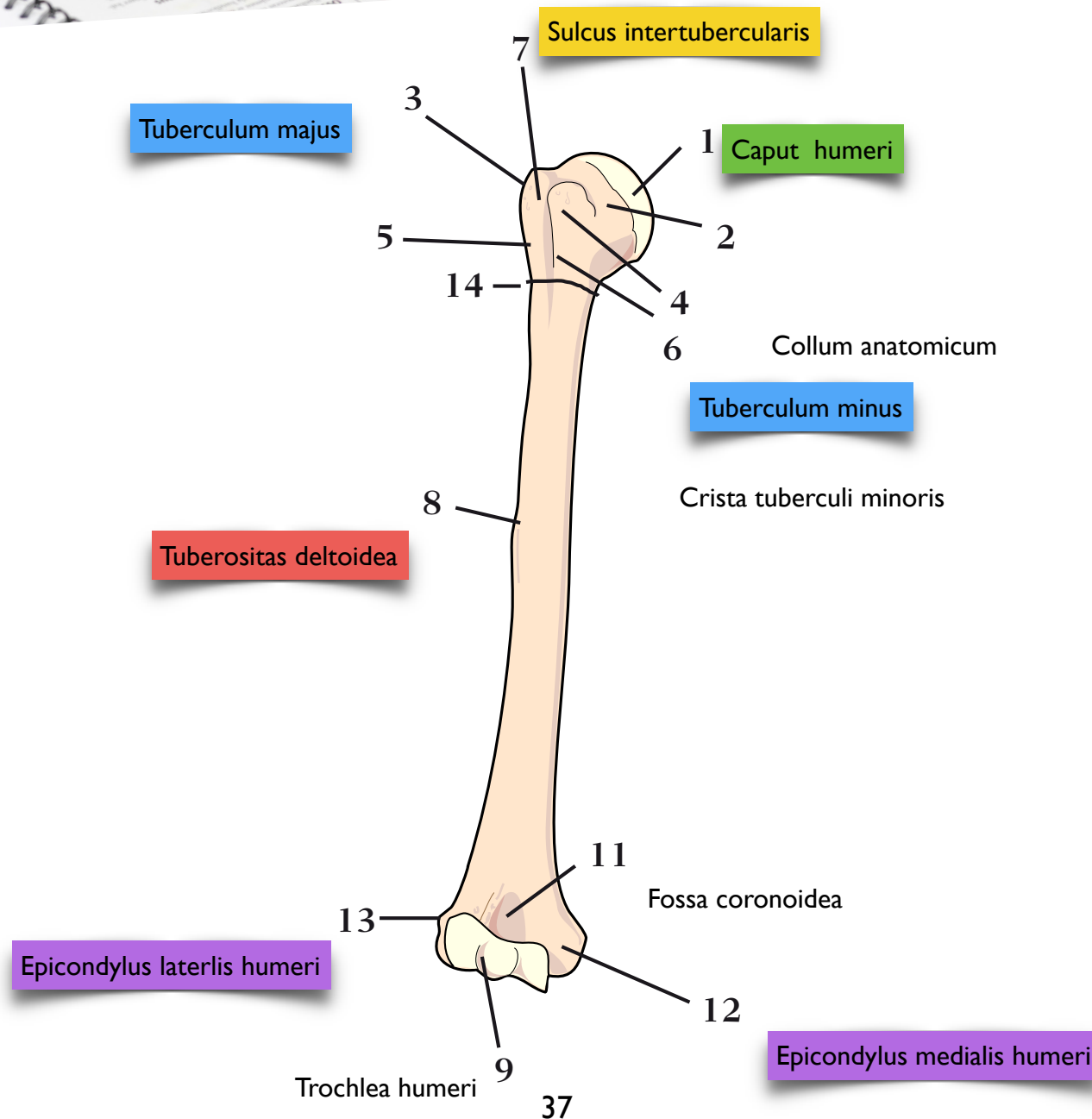





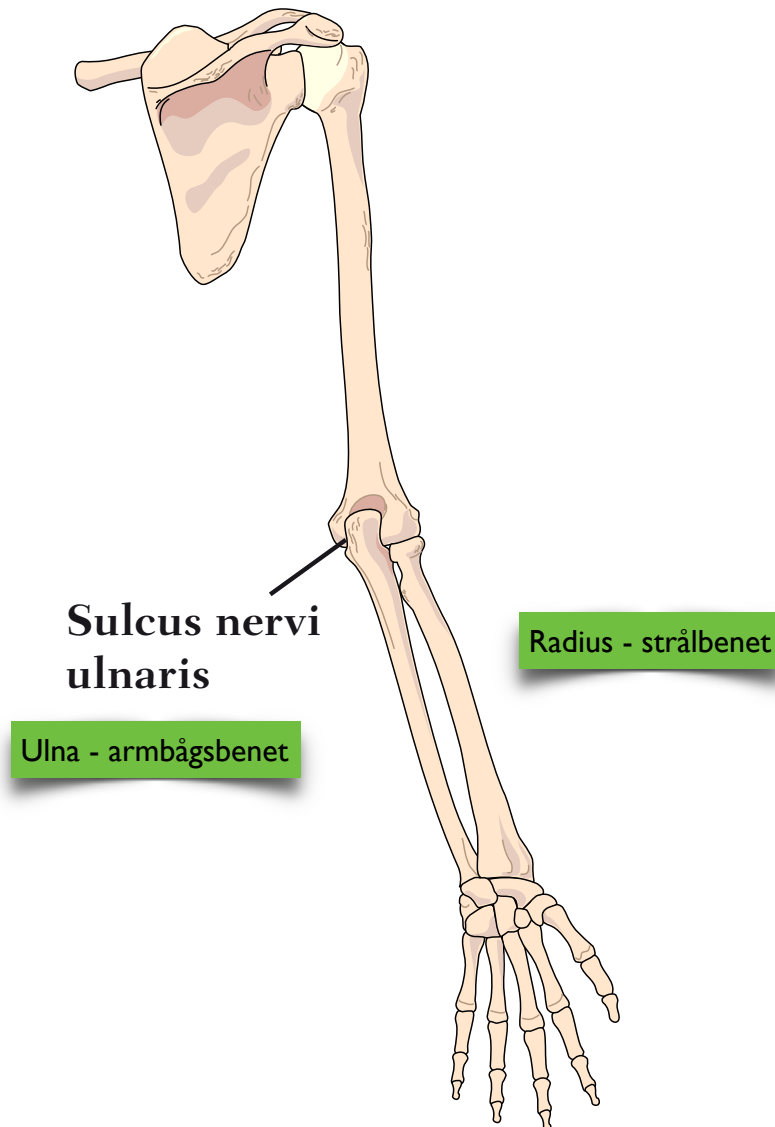



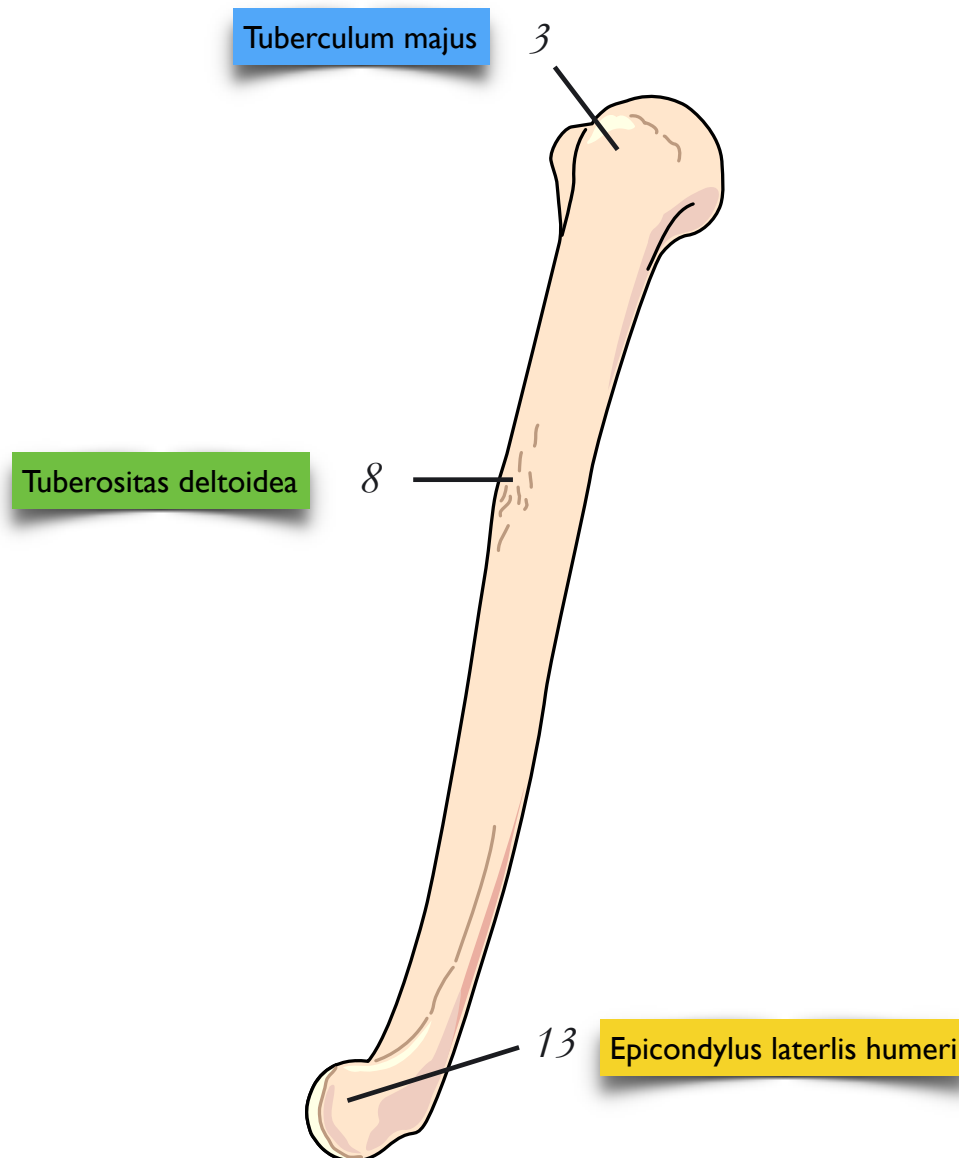



Ulna - armbågsbenet





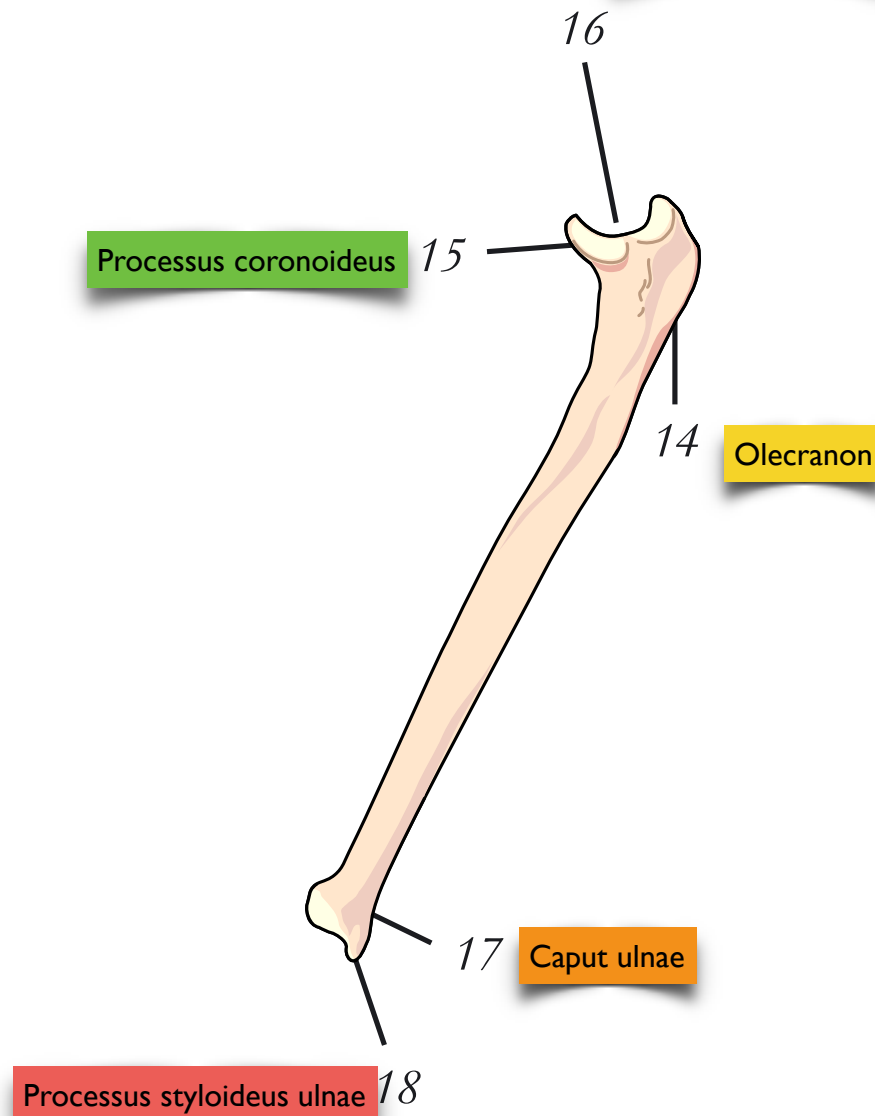



Radius - strålbenet

19 Caput radii

Tuberositas radii

20

Processus styloides radii

21





Ossa manus - handbenen



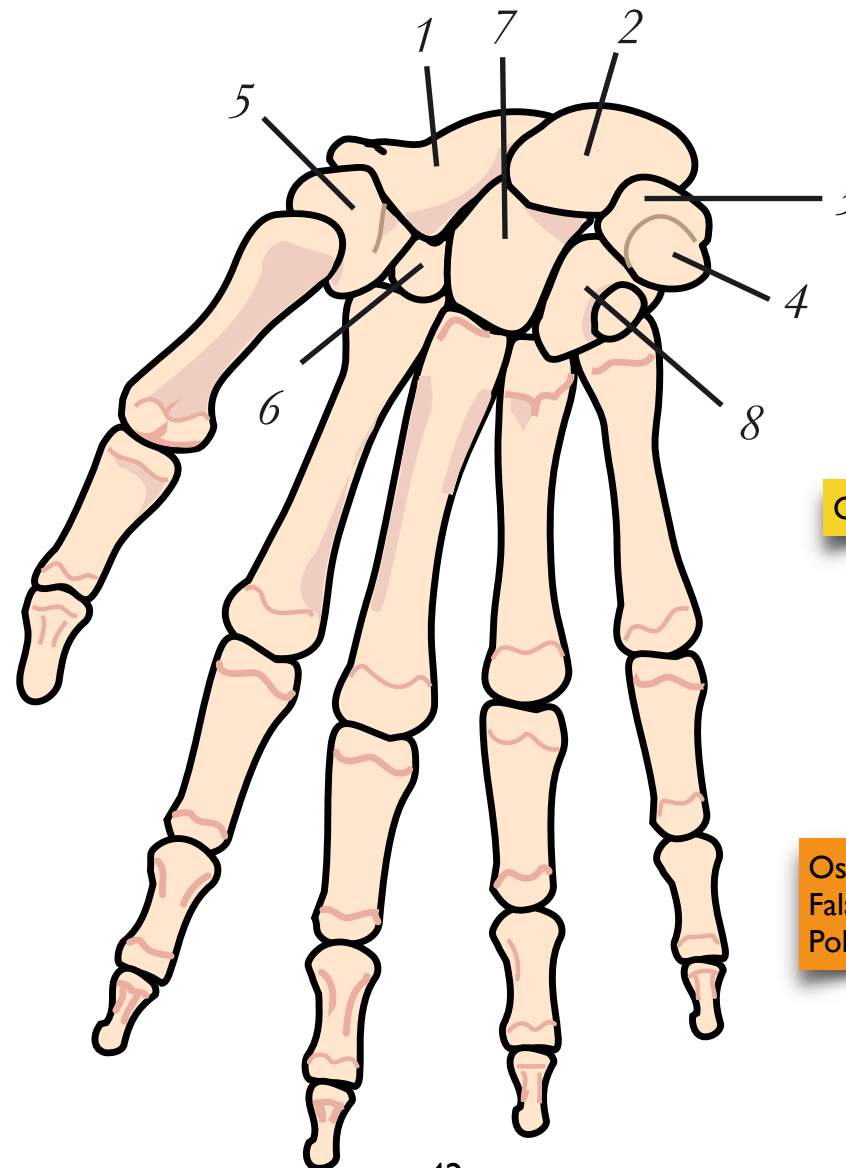

Ossa carpi
8 st ben

Ossa metacarpalia

Ossa digitorum manus
Falanger
Pollex - tumme



johan@starre.se

